Human Anatomy Word Search

Puzzle 53

ANTERIOR
BOUNDARY
CERVICAL
GROIN
MORPHOLOGY
PLEURAL
STRUCTURE
SUPINE

BODY
CEPHALIC
ENDOCRANIAL
MEMBRANE
ORBIT
SKULL
SUBSCAPULAR
VERTEBRAL

Human Anatomy Word Search

Puzzle-Solution 53



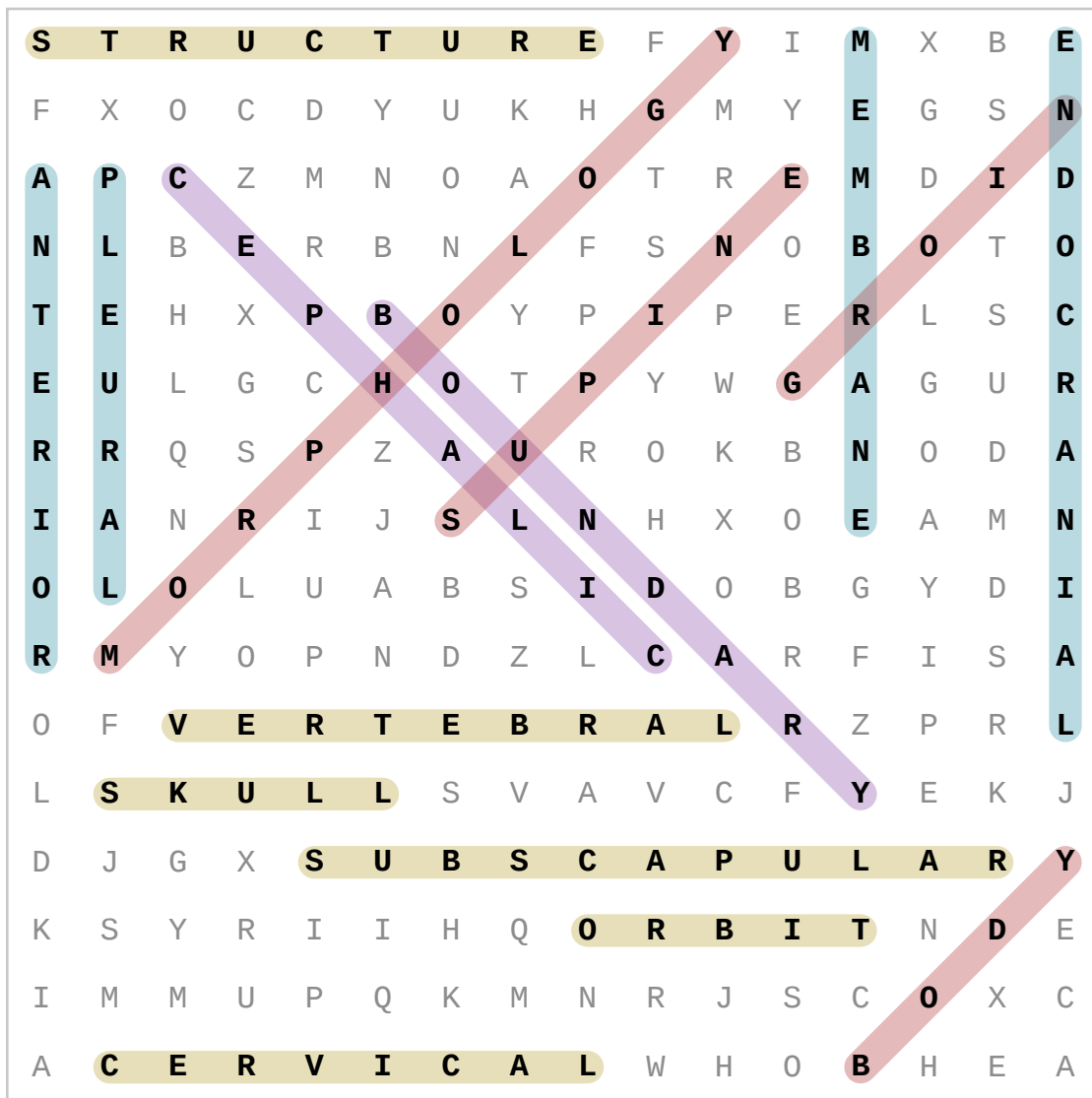

ANTERIOR
BOUNDARY
CERVICAL
GROIN
MORPHOLOGY
PLEURAL
STRUCTURE
SUPINE

BODY
CEPHALIC
ENDOCRANIAL
MEMBRANE
ORBIT
SKULL
SUBSCAPULAR
VERTEBRAL