# Human Anatomy Word Search

## Puzzle 55

**ABDUCTION  
BACK  
CEPHALIC  
FINGER  
MANDIBULAR  
PELVIC  
SUBCLAVIAN  
TISSUE**

**AXILLARY  
CARPAL  
COCCYGEAL  
LINEAR  
ORBIT  
PLANTAR  
SURGICAL  
VISCERAL**

# Human Anatomy Word Search

## Puzzle-Solution 55



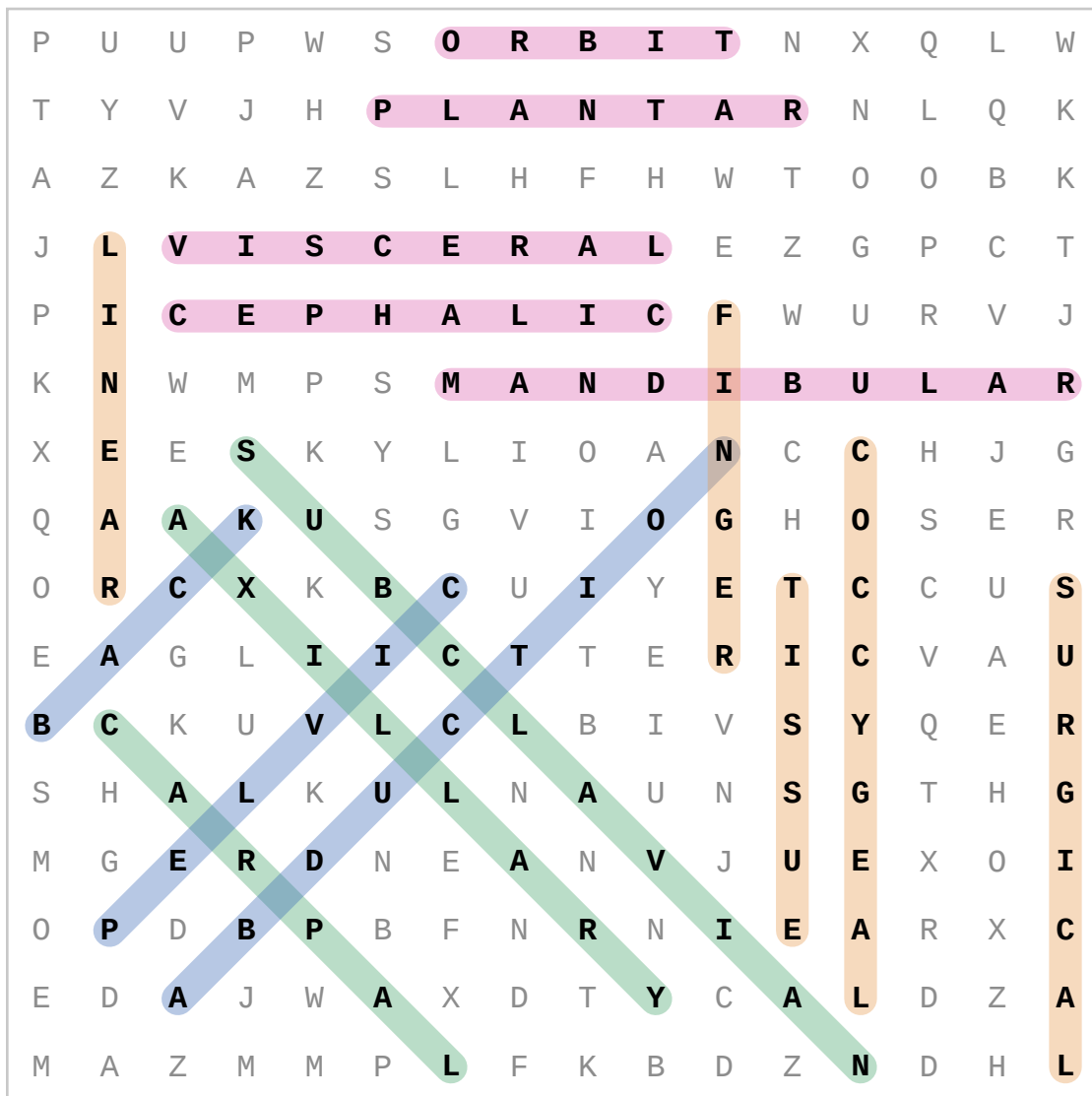

**ABDUCTION**  
**BACK**  
**CEPHALIC**  
**FINGER**  
**MANDIBULAR**  
**PELVIC**  
**SUBCLAVIAN**  
**TISSUE**

**AXILLARY**  
**CARPAL**  
**COCCYGEAL**  
**LINEAR**  
**ORBIT**  
**PLANTAR**  
**SURGICAL**  
**VISCERAL**