Human Anatomy Word Search

Puzzle 57

ARTICULAR
BUCCAL
FEMORAL
LIMB
NASAL
PECTORAL
PERITONEAL
TISSUE

BACK
CHEST
HEAD
LINEAR
OBLIQUE
PERICARDIAL
RADIAL
WAIST

Human Anatomy Word Search

Puzzle-Solution 57



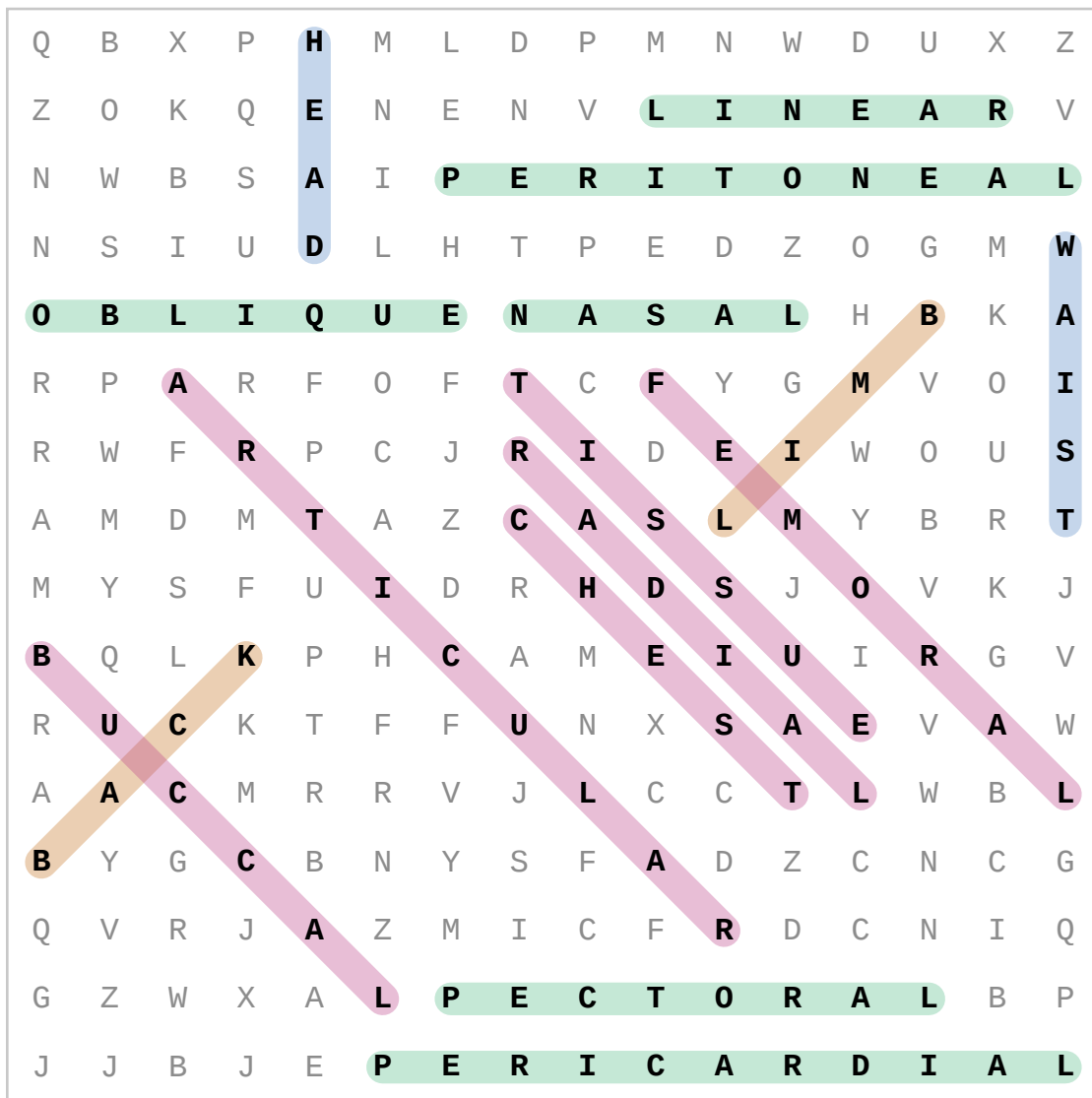

ARTICULAR
BUCCAL
FEMORAL
LIMB
NASAL
PECTORAL
PERITONEAL
TISSUE

BACK
CHEST
HEAD
LINEAR
OBLIQUE
PERICARDIAL
RADIAL
WAIST