Human Anatomy Word Search

Puzzle 58

CARPAL
DORSAL
FIBROUS
MEMBRANE
NASAL
RIB
SUPERFICIAL
UPPER

CAVITY
EPITHELIAL
LATERAL
MORPHOLOGY
POSTERIOR
SUBCUTANEOUS
TONGUE
WRIST

Human Anatomy Word Search

Puzzle-Solution 58



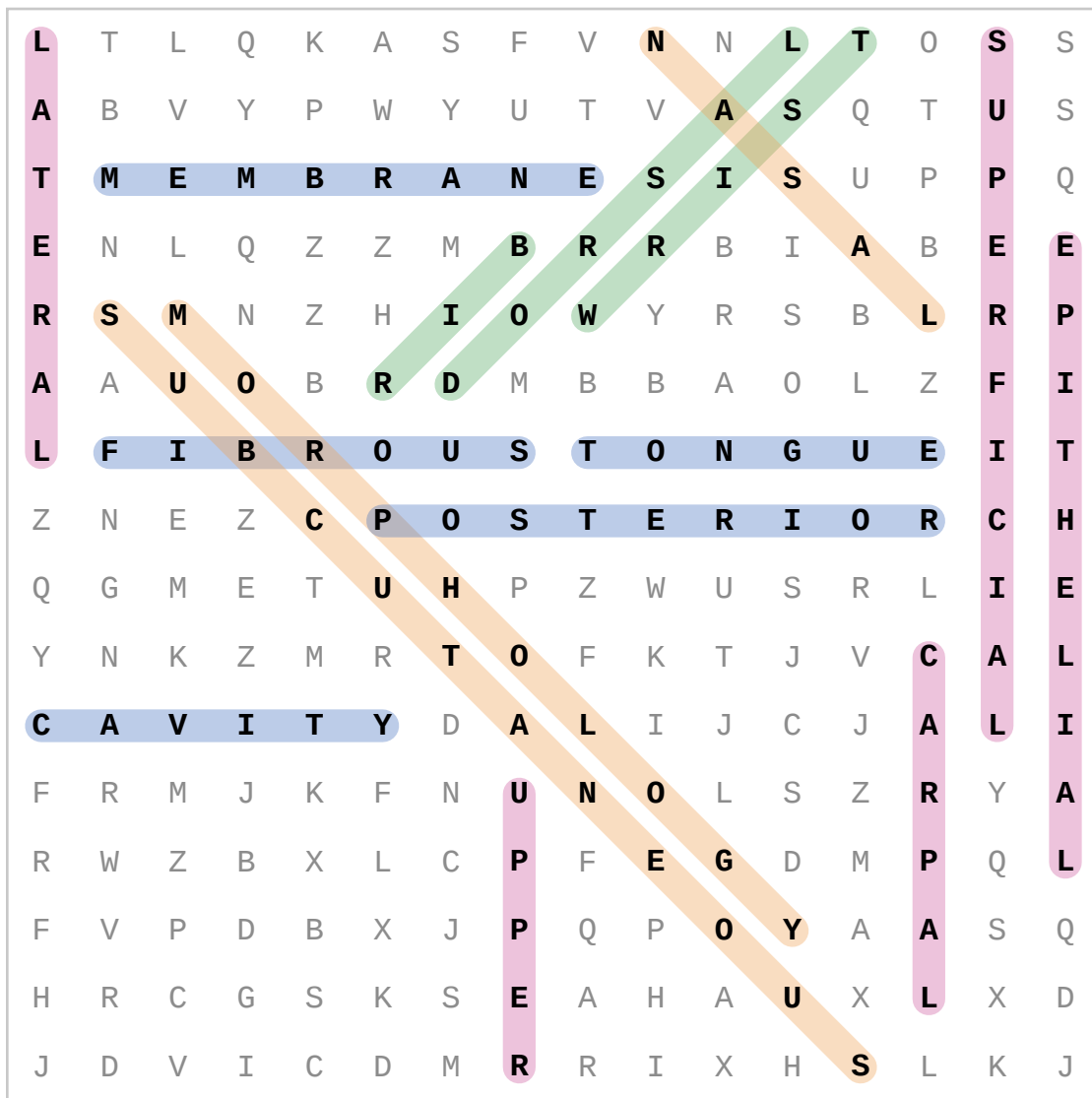

CARPAL
DORSAL
FIBROUS
MEMBRANE
NASAL
RIB
SUPERFICIAL
UPPER

CAVITY
EPITHELIAL
LATERAL
MORPHOLOGY
POSTERIOR
SUBCUTANEOUS
TONGUE
WRIST