Human Anatomy Word Search

Puzzle 59

ABDOMINAL
BODYCAVITY
CERVICAL
DORSAL
INFERIOR
MAXILLARY
PERICARDIAL
SIDE

ANATOMY
CALF
CLAVICULAR
FACIAL
JOINT
MUSCULATURE
POPLITEAL
UPPER

Human Anatomy Word Search

Puzzle-Solution 59



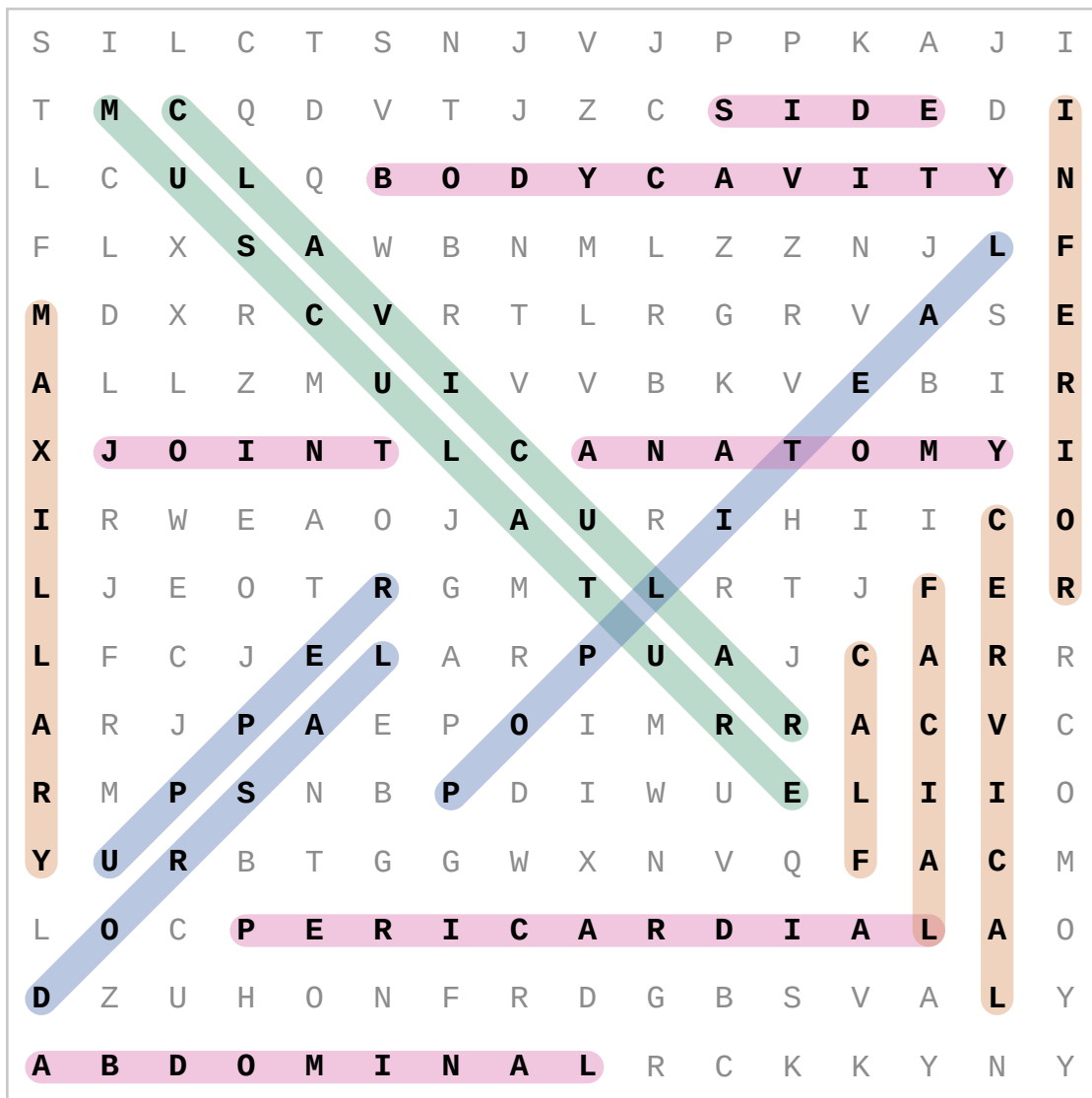

ABDOMINAL
BODYCAVITY
CERVICAL
DORSAL
INFERIOR
MAXILLARY
PERICARDIAL
SIDE

ANATOMY
CALF
CLAVICULAR
FACIAL
JOINT
MUSCULATURE
POPLITEAL
UPPER