Human Anatomy Word Search

Puzzle 6

APEX
BODY
FASCIAL
PALM
PATELLAR
SHIN
SUBCLAVIAN
UPPER

ARTICULATION
CARPAL
KNEE
PARIETAL
PROJECTION
STRUCTURE
THORACIC
WAIST

Human Anatomy Word Search

Puzzle-Solution 6



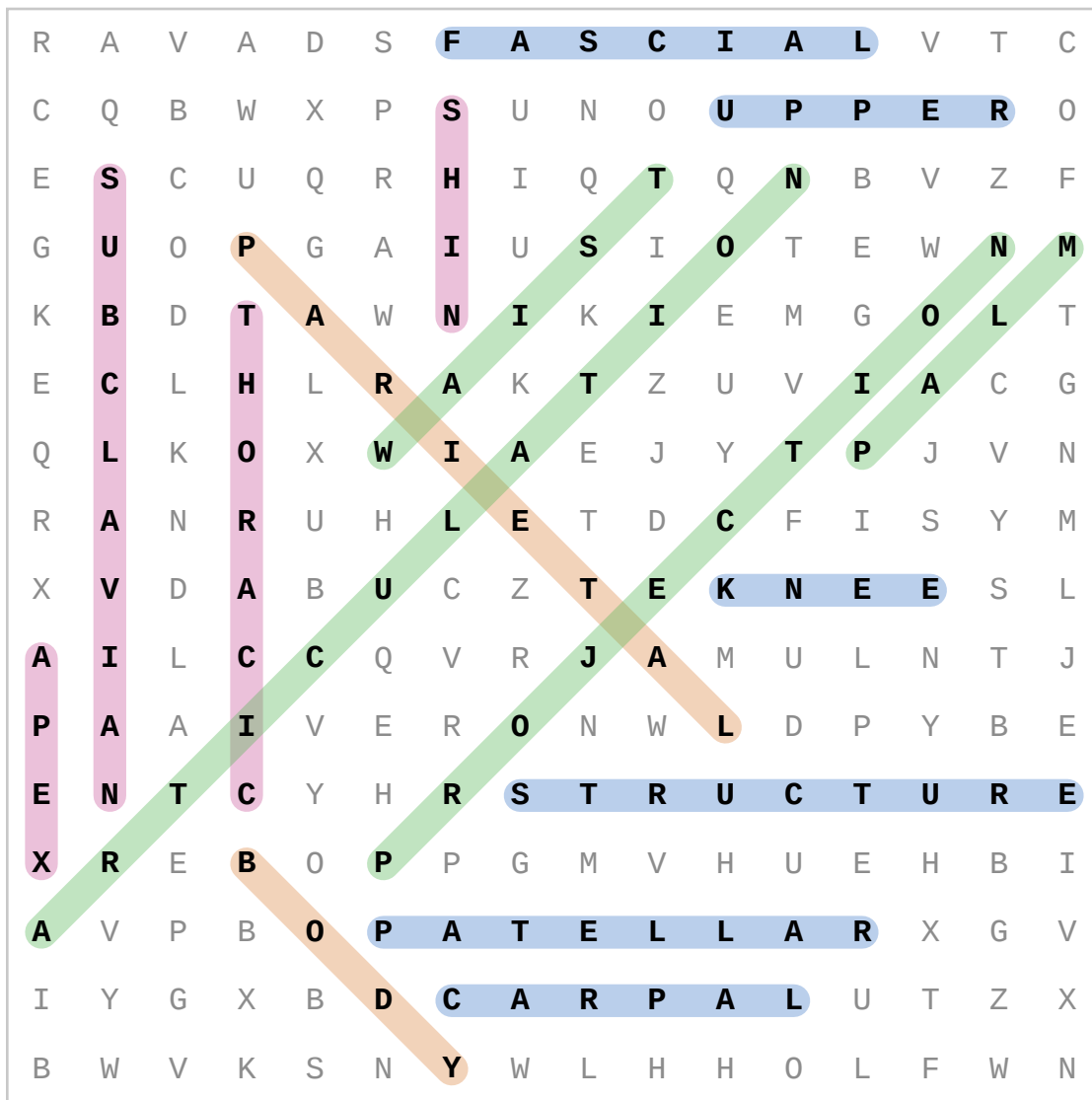

APEX
BODY
FASCIAL
PALM
PATELLAR
SHIN
SUBCLAVIAN
UPPER

ARTICULATION
CARPAL
KNEE
PARIETAL
PROJECTION
STRUCTURE
THORACIC
WAIST