Human Anatomy Word Search

Puzzle 60

ABDUCTION
BODY
CERVICAL
CONNECTIVE
LIMB
MANDIBULAR
NASAL
SPINE

ACROMIAL
CALF
COCCYGEAL
ILIOTIBIAL
LINEAR
MAXILLARY
PERICARDIAL
TRANSVERSE

Human Anatomy Word Search

Puzzle-Solution 60



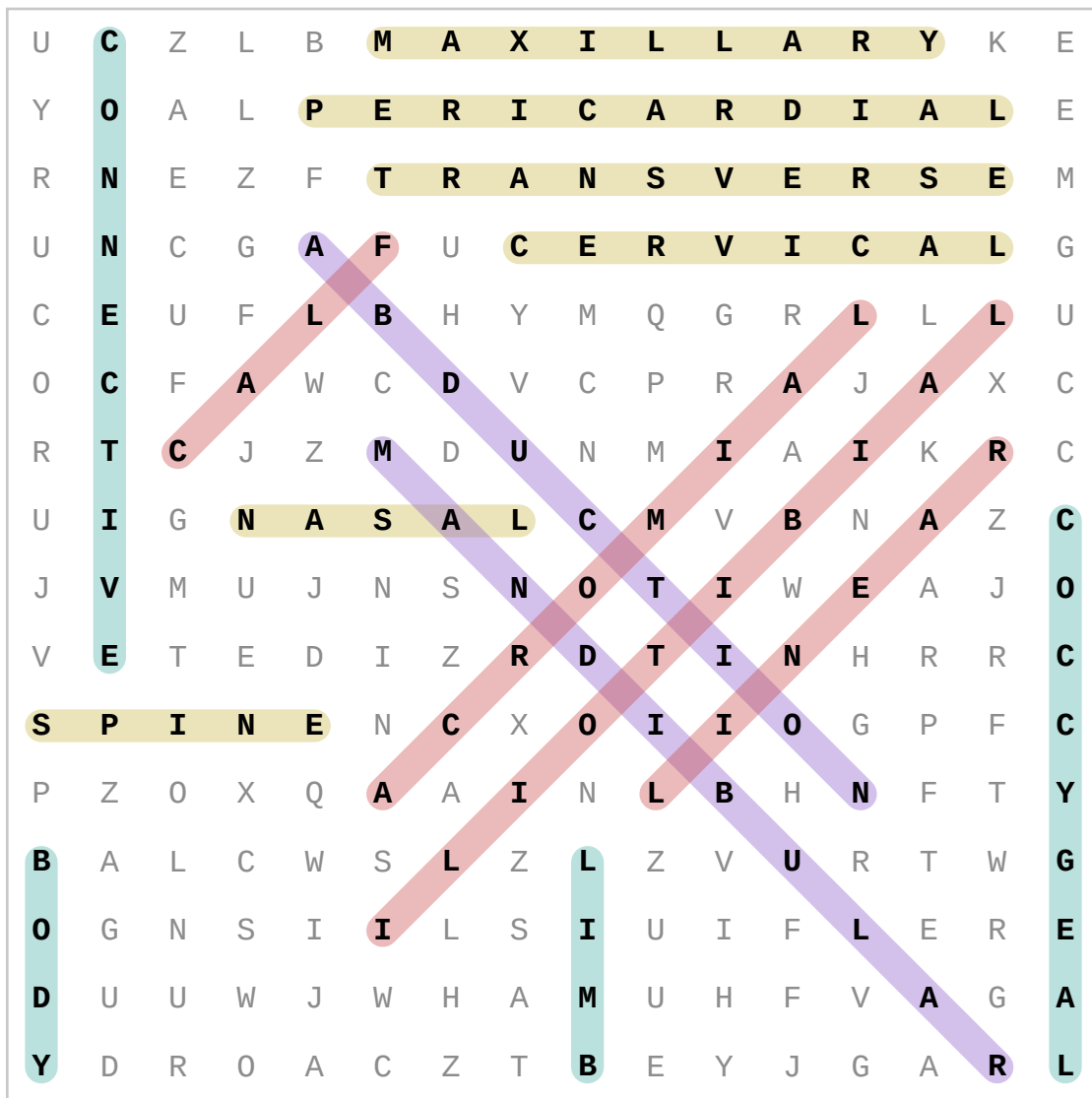

ABDUCTION
BODY
CERVICAL
CONNECTIVE
LIMB
MANDIBULAR
NASAL
SPINE

ACROMIAL
CALF
COCCYGEAL
ILIOTIBIAL
LINEAR
MAXILLARY
PERICARDIAL
TRANSVERSE