Human Anatomy Word Search

Puzzle 66

ABDOMINOPELVIC
BRANCH
CROSSSECTION
ELBOW
FIBROUS
KNEE
LIMB
SPATIAL

BODYCAVITY
CLAVICULAR
DEEP
EXTREMITY
FRONTAL
LATERAL
POPLITEAL
TISSUE

Human Anatomy Word Search

Puzzle-Solution 66



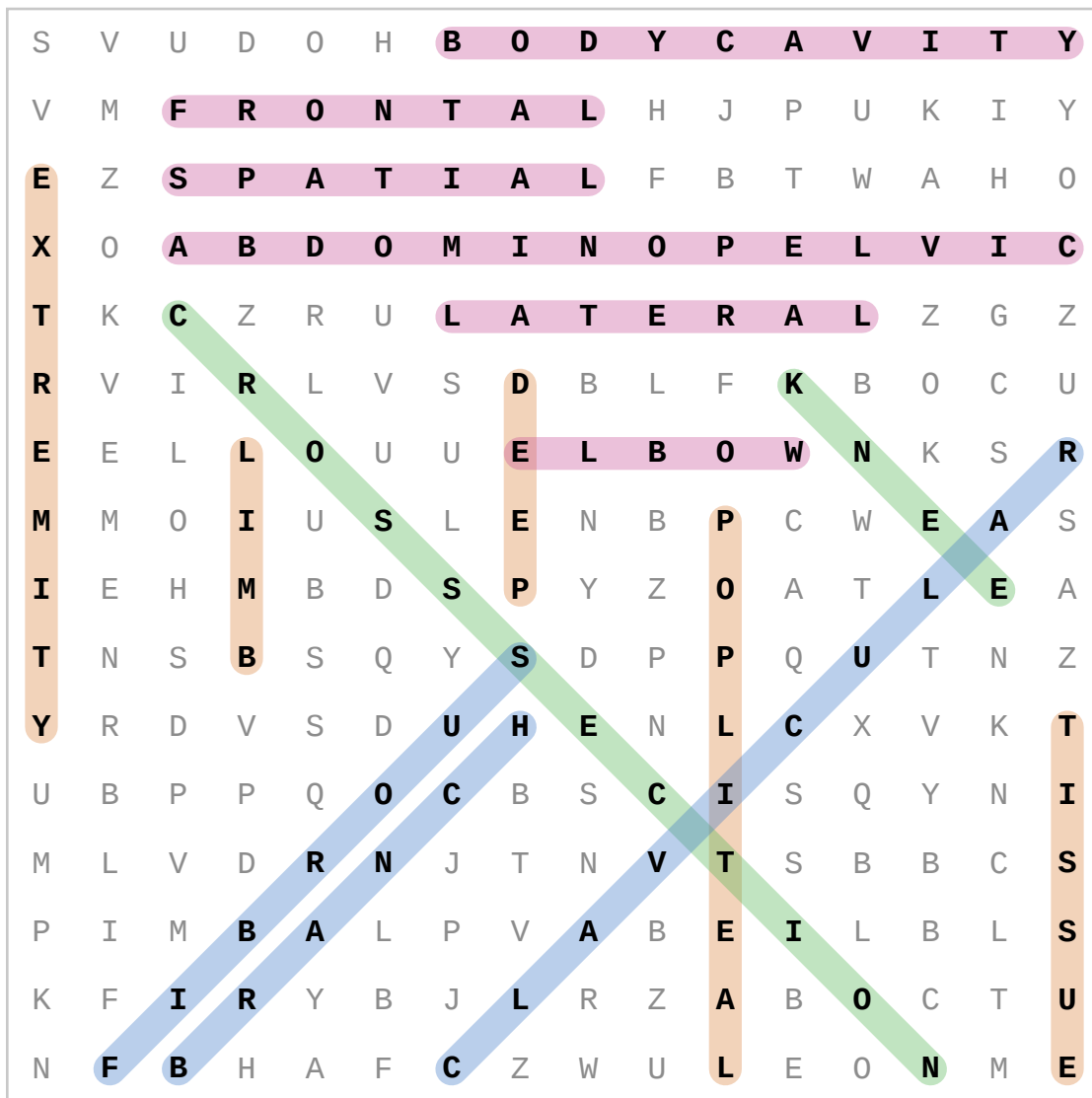

ABDOMINOPELVIC
BRANCH
CROSSSECTION
ELBOW
FIBROUS
KNEE
LIMB
SPATIAL

BODYCAVITY
CLAVICULAR
DEEP
EXTREMITY
FRONTAL
LATERAL
POPLITEAL
TISSUE