Human Anatomy Word Search

Puzzle 68

ABDUCTION
AXILLARY
CLAVICULAR
FOREARM
INTERNAL
ORBIT
SUBLINGUAL
SUPERIOR

APPENDAGE
CHIN
ENDOCRANIAL
FRONTAL
MEDIAL
SAGITTAL
SUBSCAPULAR
TORSO

Human Anatomy Word Search

Puzzle-Solution 68



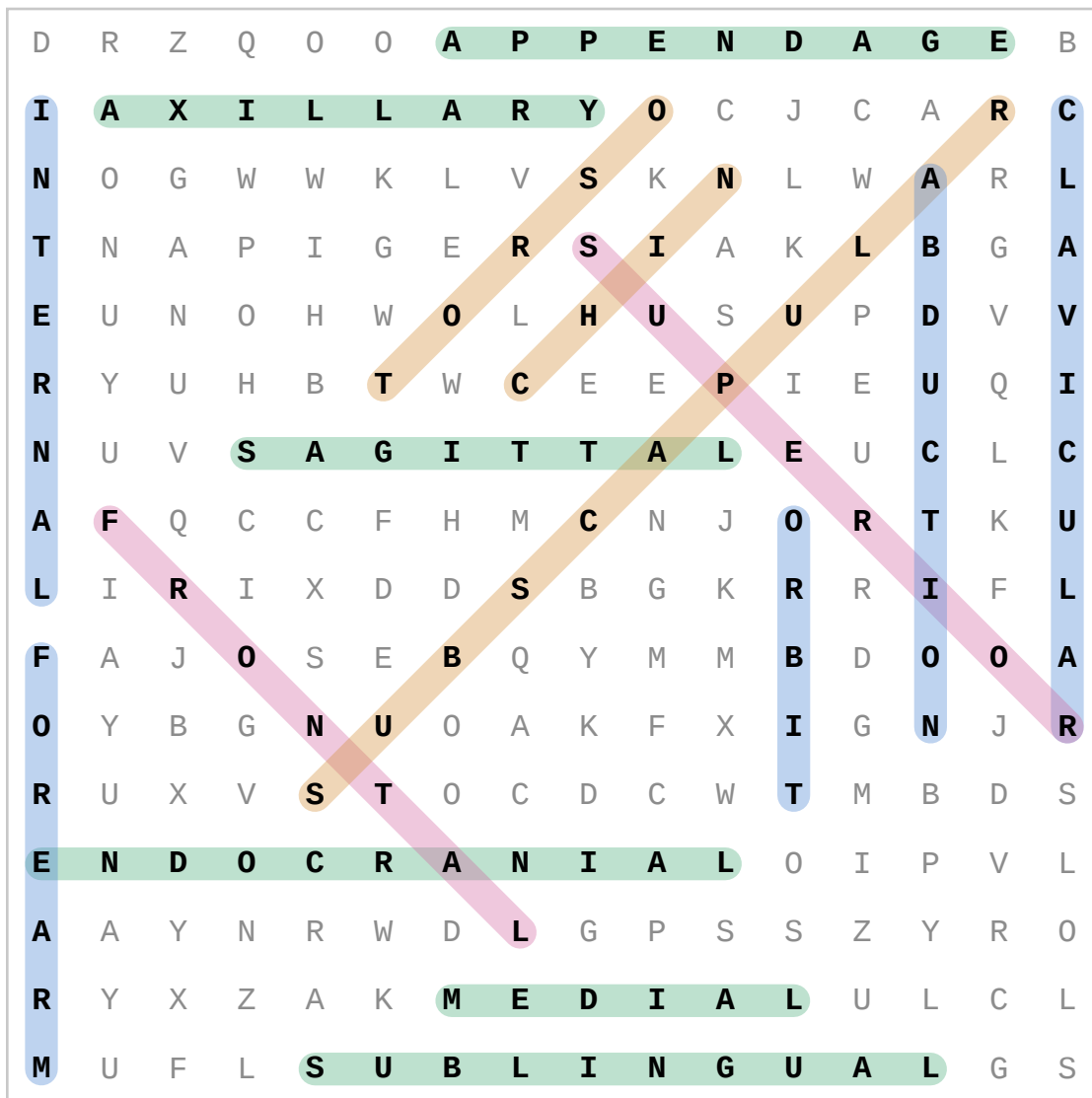

ABDUCTION
AXILLARY
CLAVICULAR
FOREARM
INTERNAL
ORBIT
SUBLINGUAL
SUPERIOR

APPENDAGE
CHIN
ENDOCRANIAL
FRONTAL
MEDIAL
SAGITTAL
SUBSCAPULAR
TORSO