Human Anatomy Word Search

Puzzle 7

AXILLARY
CHEEK
CLINICAL
FINGER
ILIAC
PELVIC
RELATION
SUPINE

BOUNDARY
CLAVICULAR
FIBROUS
FOREHEAD
MORPHOLOGY
PERICARDIAL
STRUCTURE
WRIST

Human Anatomy Word Search

Puzzle-Solution 7



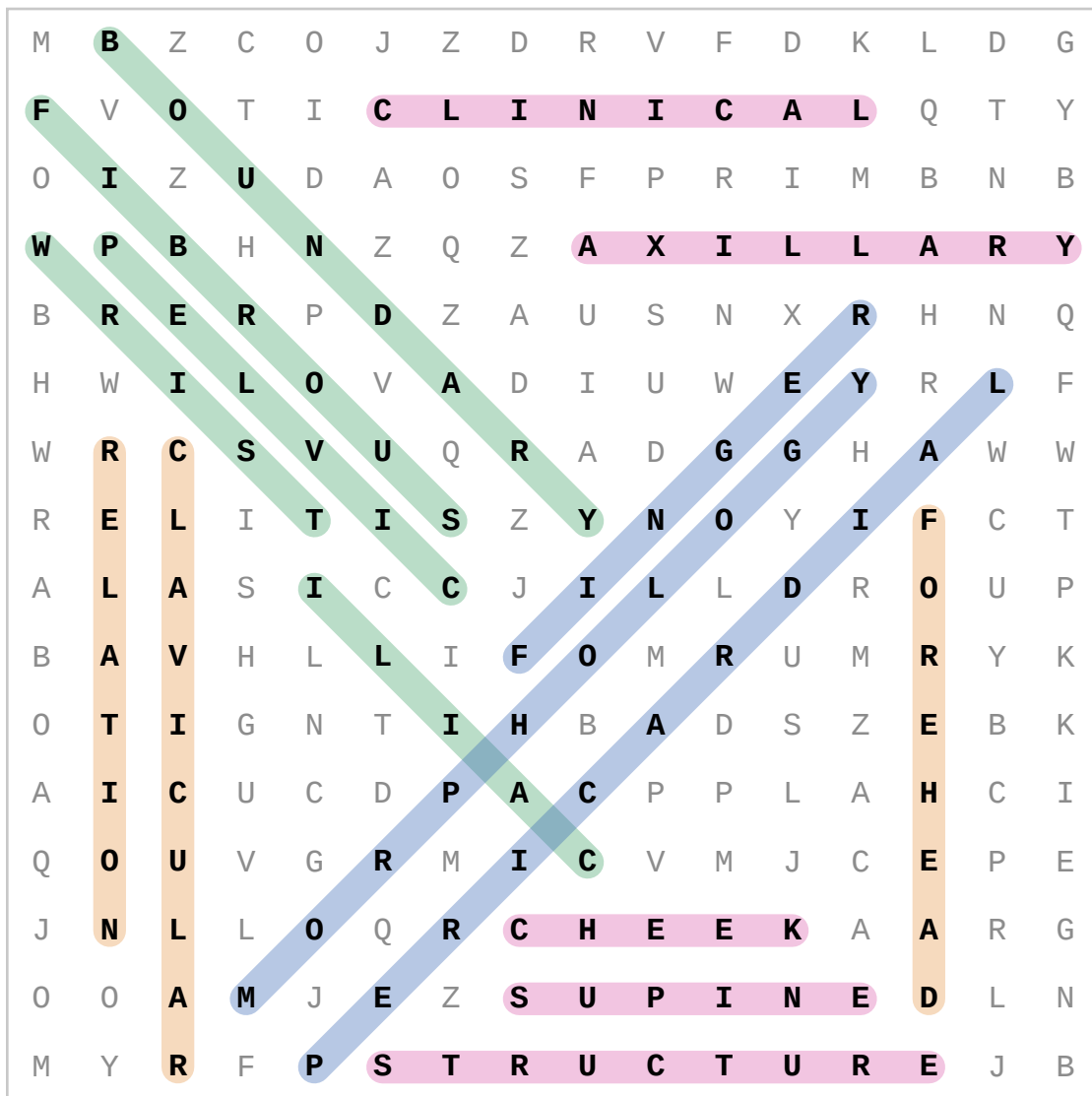

AXILLARY
CHEEK
CLINICAL
FINGER
ILIAC
PELVIC
RELATION
SUPINE

BOUNDARY
CLAVICULAR
FIBROUS
FOREHEAD
MORPHOLOGY
PERICARDIAL
STRUCTURE
WRIST