Human Anatomy Word Search

Puzzle 72

ALIGNMENT
AXILLA
EPITHELIAL
FIBROUS
MORPHOLOGY
PATELLAR
SHOULDER
SPINE

ANATOMICAL
CLAVICULAR
FACE
ILIOTIBIAL
NECK
SCALP
SKULL
TONGUE

Human Anatomy Word Search

Puzzle-Solution 72



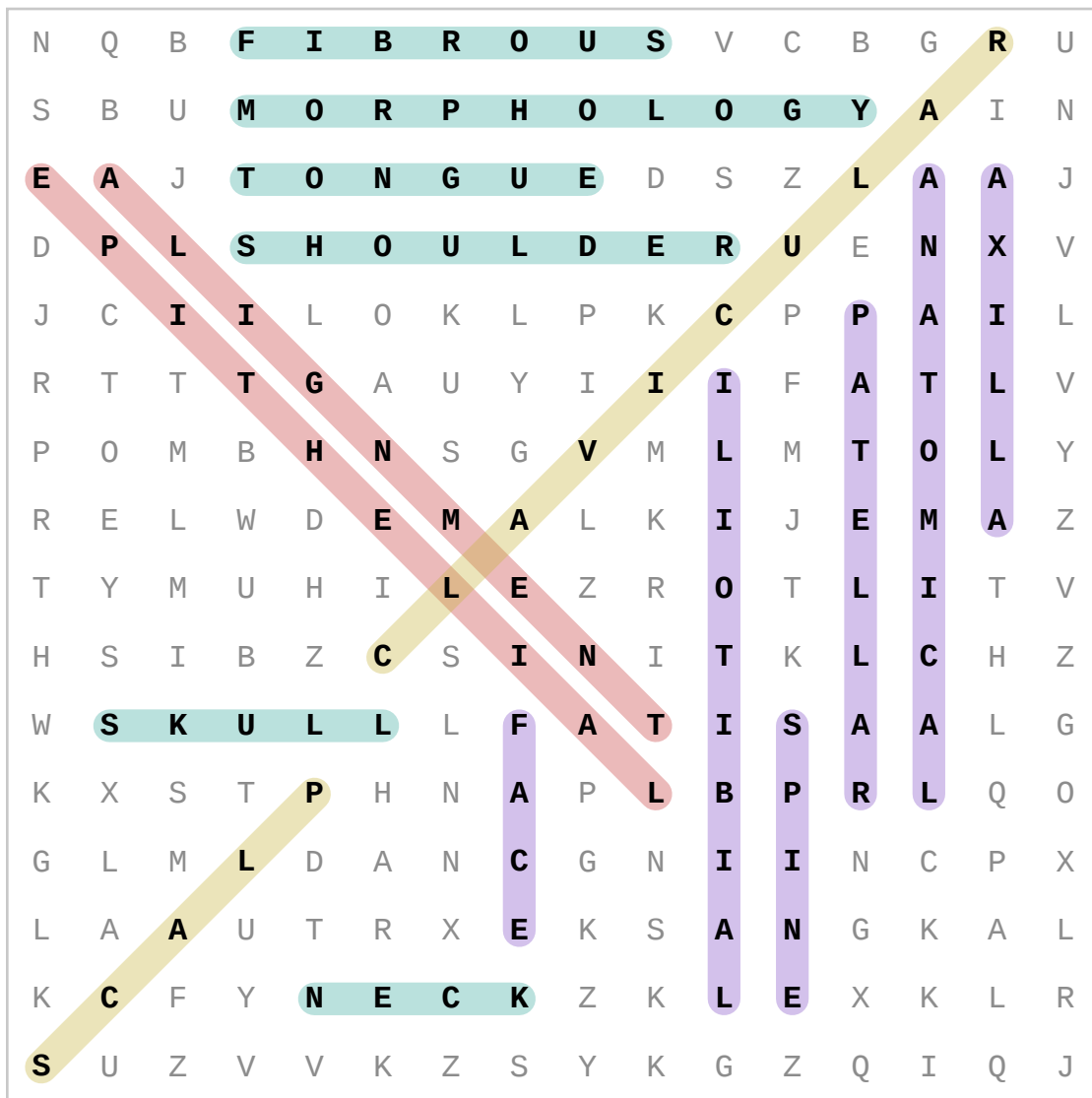

ALIGNMENT

AXILLA

EPITHELIAL

FIBROUS

MORPHOLOGY

PATELLAR

SHOULDER

SPINE

ANATOMICAL

CLAVICULAR

FACE

ILIOTIBIAL

NECK

SCALP

SKULL

TONGUE