Human Anatomy Word Search

Puzzle 73

ACROMIAL
FACIAL
FIBROUS
HAND
LIMB
PECTORAL
SAGITTAL
TORSO

CHEEK
FEMORAL
FORM
LATERAL
ORBITAL
REGION
TOE
TRUNK

Human Anatomy Word Search

Puzzle-Solution 73



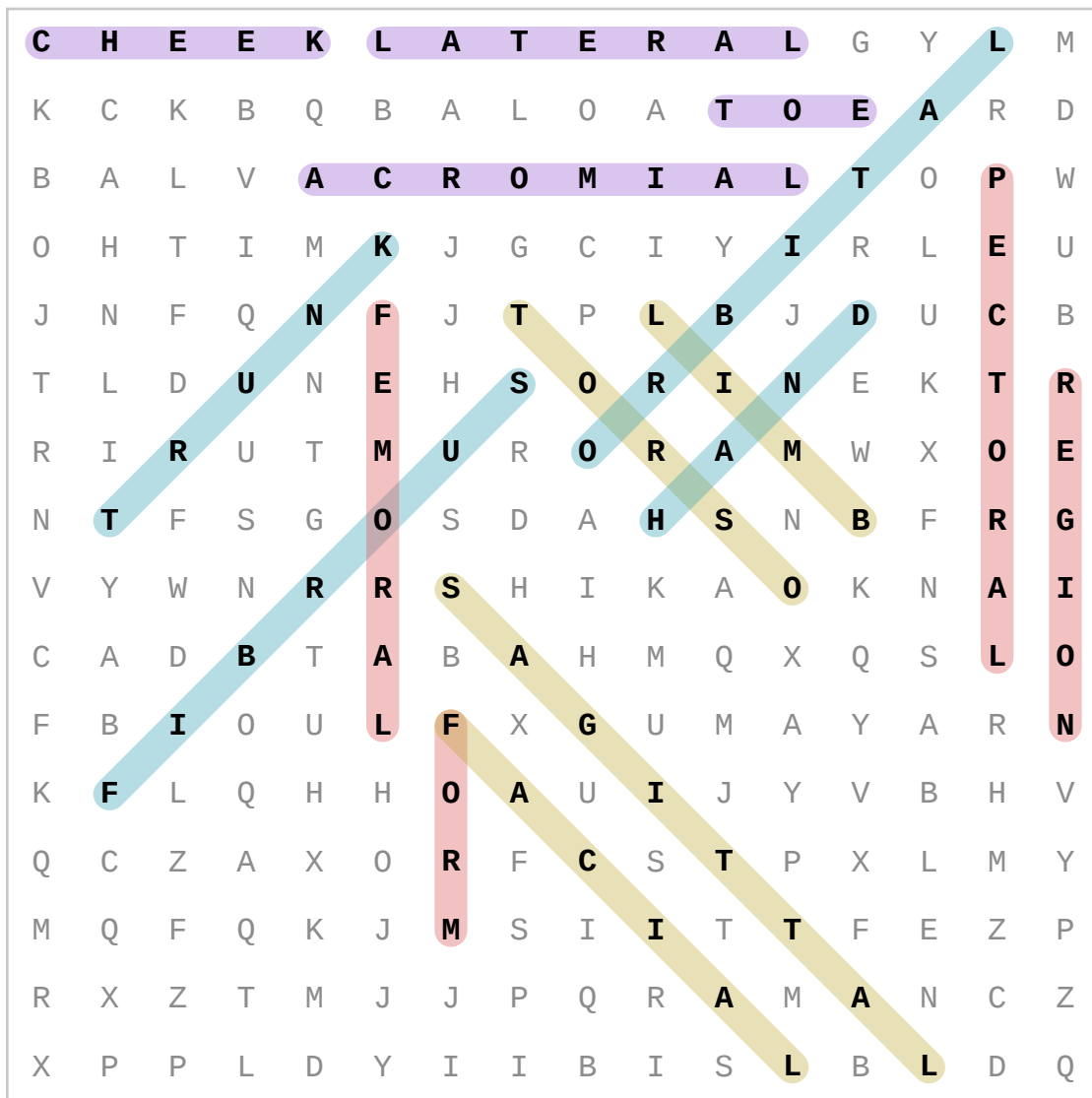

ACROMIAL
FACIAL
FIBROUS
HAND
LIMB
PECTORAL
SAGITTAL
TORSO

CHEEK
FEMORAL
FORM
LATERAL
ORBITAL
REGION
TOE
TRUNK