Human Anatomy Word Search

Puzzle 78

AXIAL
CHEST
DISTAL
FIBROUS
MEDIAL
PELVIC
POSITION
VERTEBRAL

BILATERAL
CLAVICULAR
FEMORAL
LEG
ORBITAL
PHALANGEAL
PROXIMAL
VISCERAL

Human Anatomy Word Search

Puzzle-Solution 78



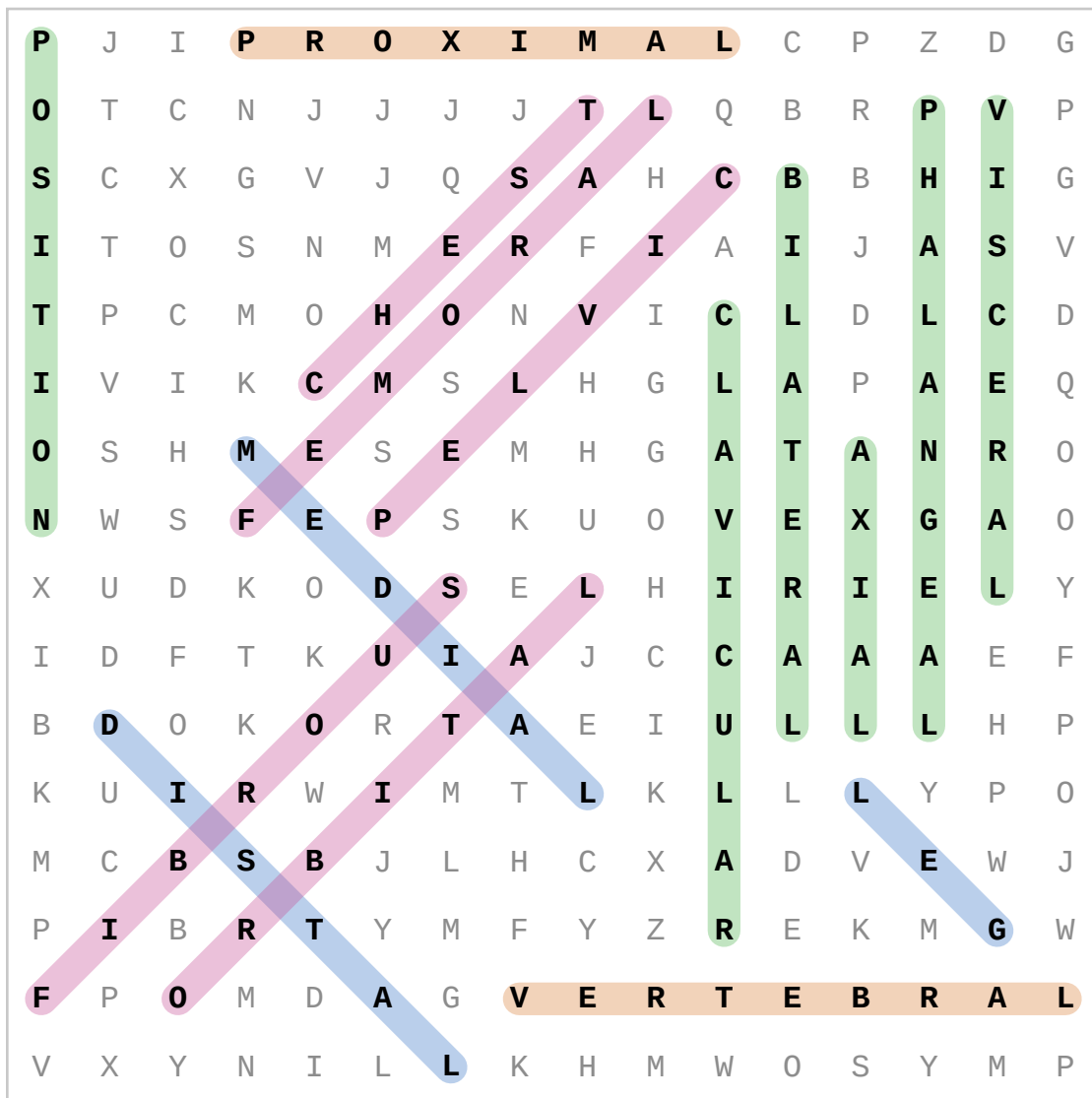

AXIAL
CHEST
DISTAL
FIBROUS
MEDIAL
PELVIC
POSITION
VERTEBRAL

BILATERAL
CLAVICULAR
FEMORAL
LEG
ORBITAL
PHALANGEAL
PROXIMAL
VISCERAL