Human Anatomy Word Search

Puzzle 79



ABDUCTION

DORSAL

FACE

ILIAC

LIMB

PATELLAR

SUBCLAVIAN

TEMPORAL

AXIAL

EPIGASTRIC

FASCIA

INTERNAL

MOUTH

POSTERIOR

SYMMETRY

VERTEBRAL

Human Anatomy Word Search

Puzzle-Solution 79



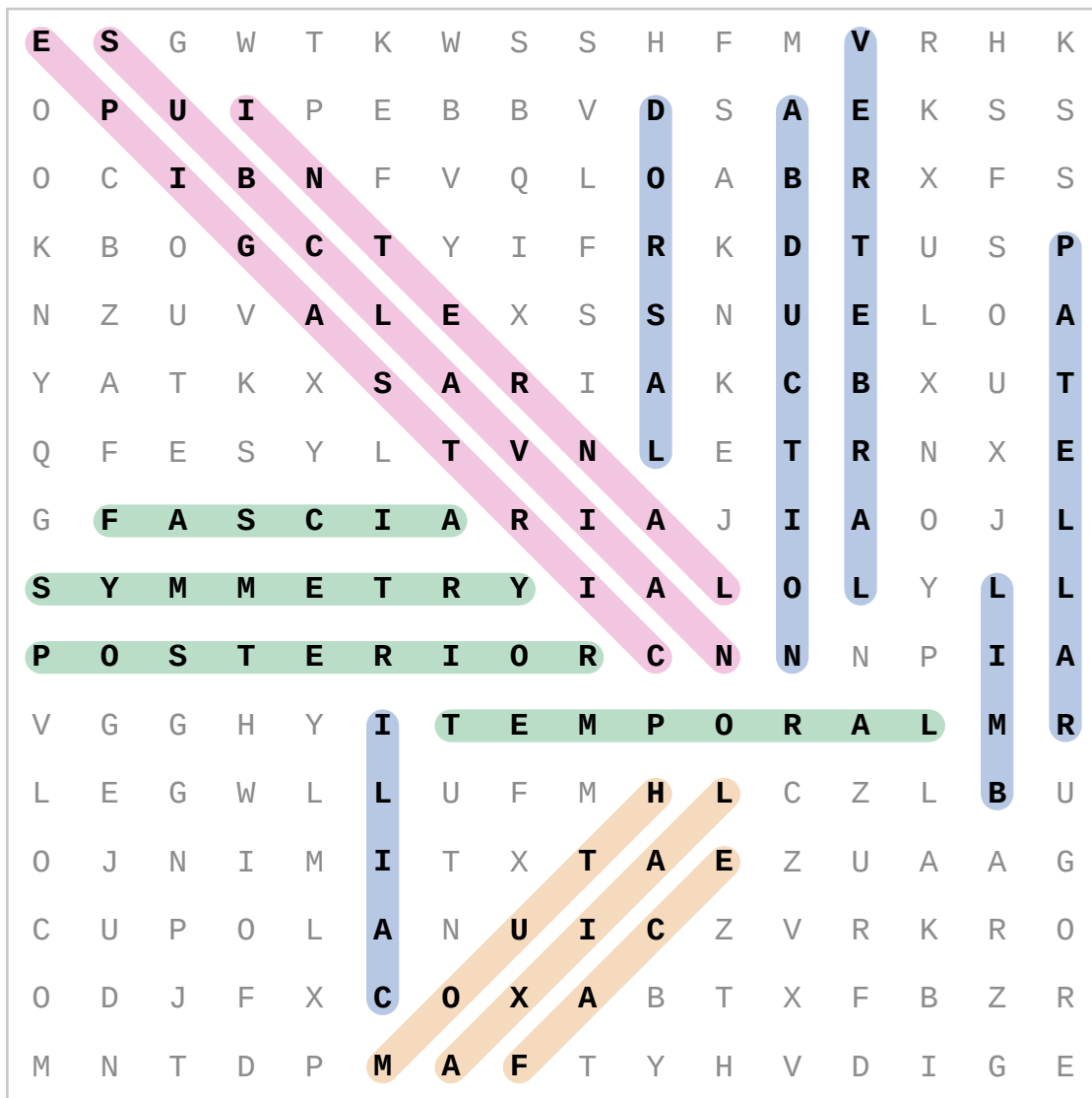

ABDUCTION
DORSAL
FACE
ILIAC
LIMB
PATELLAR
SUBCLAVIAN
TEMPORAL

AXIAL
EPIGASTRIC
FASCIA
INTERNAL
MOUTH
POSTERIOR
SYMMETRY
VERTEBRAL