Human Anatomy Word Search

Puzzle 8



ABDUCTION

DIGIT

FOOT

JOINT

NERVE

PLANTAR

SECTION

THORACIC

CONNECTIVE

DORSAL

INGUINAL

LUMBAR

PALMAR

POPLITEAL

SUBLINGUAL

TORSO

Human Anatomy Word Search

Puzzle-Solution 8



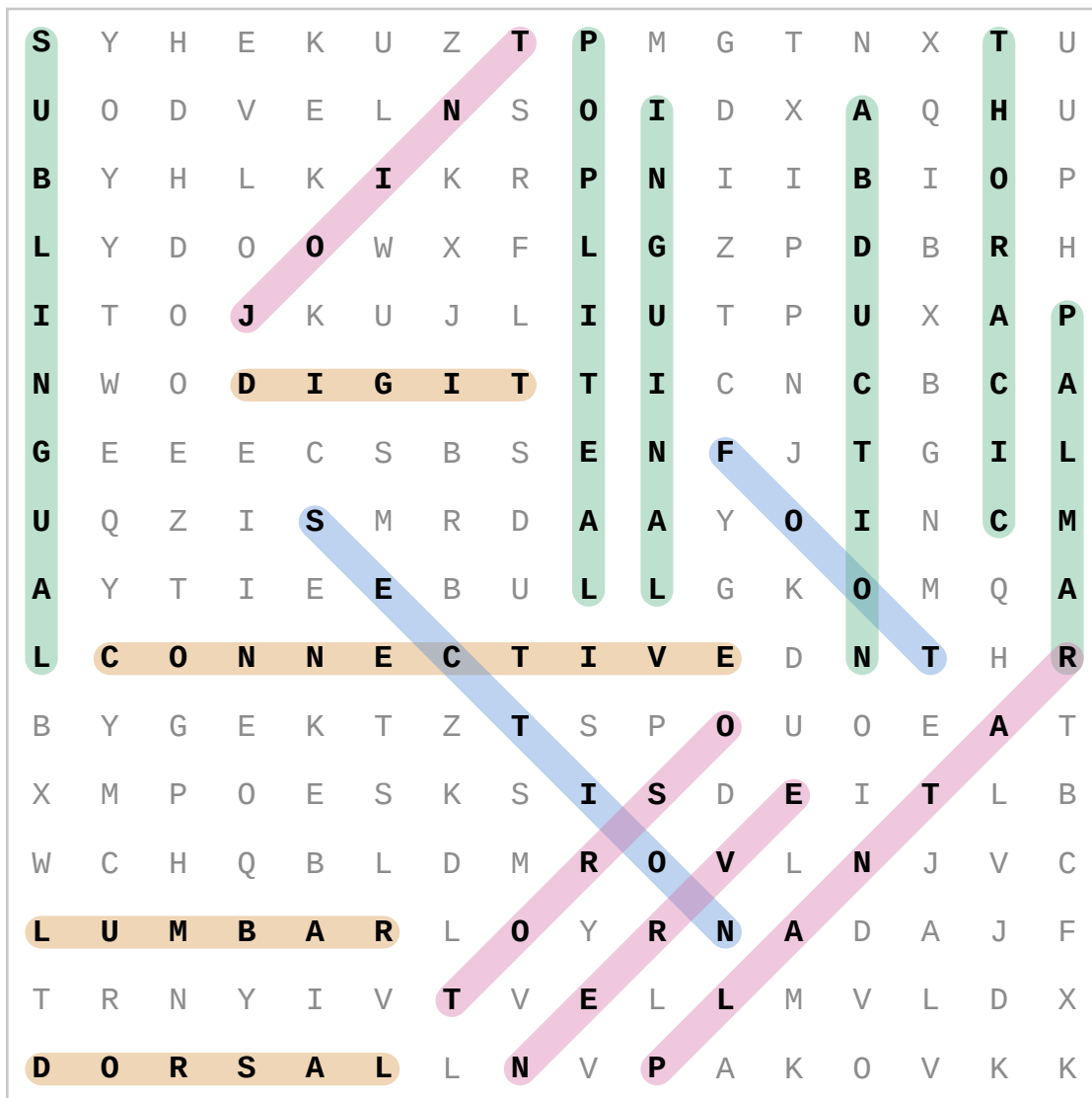

ABDUCTION

DIGIT

FOOT

JOINT

NERVE

PLANTAR

SECTION

THORACIC

CONNECTIVE

DORSAL

INGUINAL

LUMBAR

PALMAR

POPLITEAL

SUBLINGUAL

TORSO