Human Anatomy Word Search

Puzzle 81

ANKLE
BUCCAL
HAND
MORPHOLOGY
PHALANGEAL
POSITION
RIGHT
SPATIAL

BRANCH
CUBITAL
MIDLINE
ORBIT
PLANTAR
RETROPERITONEAL
SHIN
TRANSVERSE

Human Anatomy Word Search

Puzzle-Solution 81



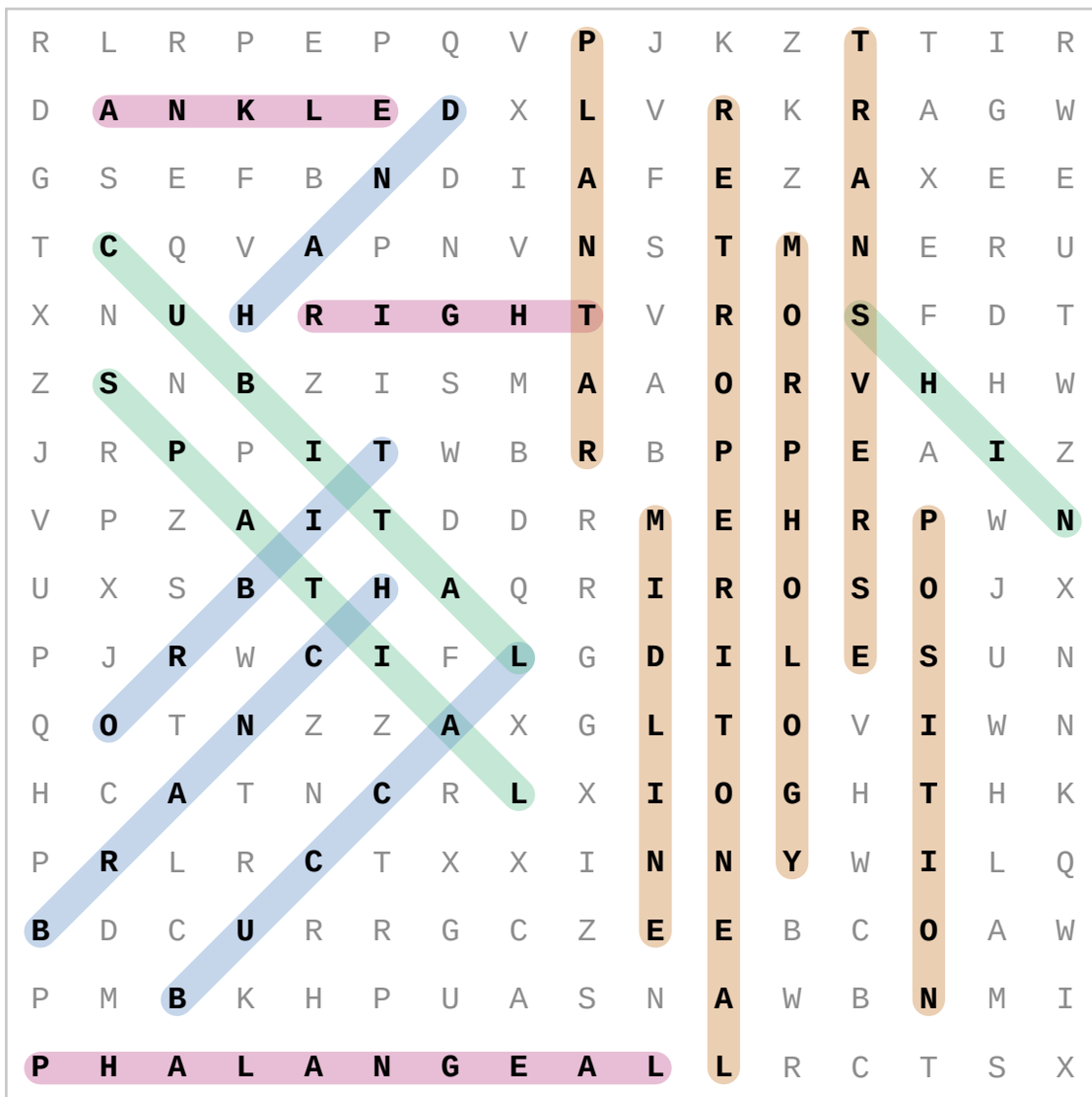

ANKLE
BUCCAL
HAND
MORPHOLOGY
PHALANGEAL
POSITION
RIGHT
SPATIAL

BRANCH
CUBITAL
MIDLINE
ORBIT
PLANTAR
RETROPERITONEAL
SHIN
TRANSVERSE