Human Anatomy Word Search

Puzzle 82

ALIGNMENT
BRANCH
EPITHELIAL
ILIOTIBIAL
MEDIAL
OBLIQUE
SPINE
SUPERFICIAL

ANATOMICAL
CERVICAL
HEEL
KNEE
MESENTERY
RELATION
STRUCTURE
TONGUE

Human Anatomy Word Search

Puzzle-Solution 82



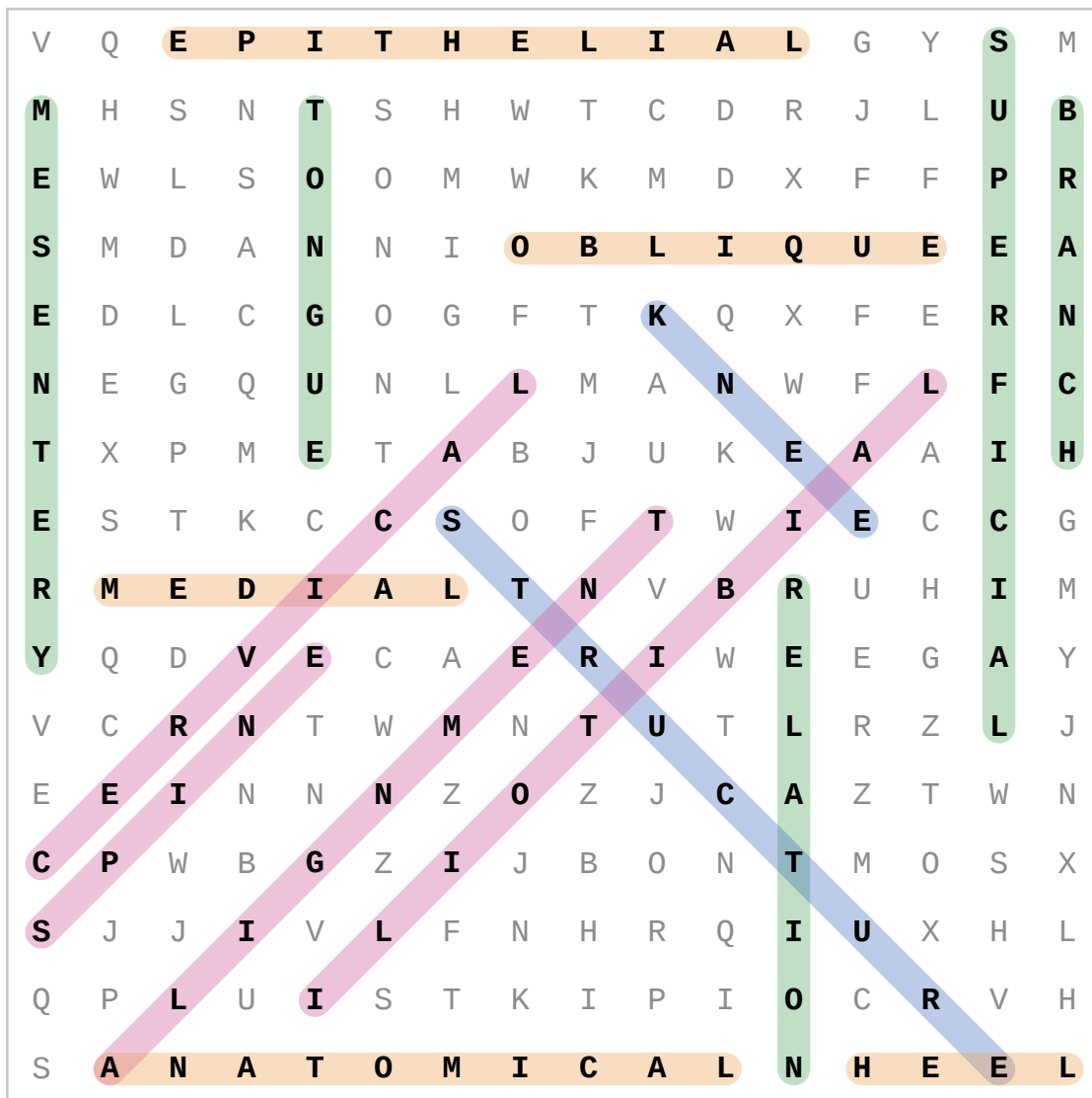

ALIGNMENT
BRANCH
EPITHELIAL
ILIOTIBIAL
MEDIAL
OBLIQUE
SPINE
SUPERFICIAL

ANATOMICAL
CERVICAL
HEEL
KNEE
MESENTERY
RELATION
STRUCTURE
TONGUE