Human Anatomy Word Search

Puzzle 86

ACCESSORY
EXTREMITY
INGUINAL
NERVE
ORGAN
RADIAL
SHOULDER
TRUNK

BRANCH
FOREHEAD
NASAL
NUCHAL
PERICARDIAL
SCALP
THIGH
VISCERAL

Human Anatomy Word Search

Puzzle-Solution 86



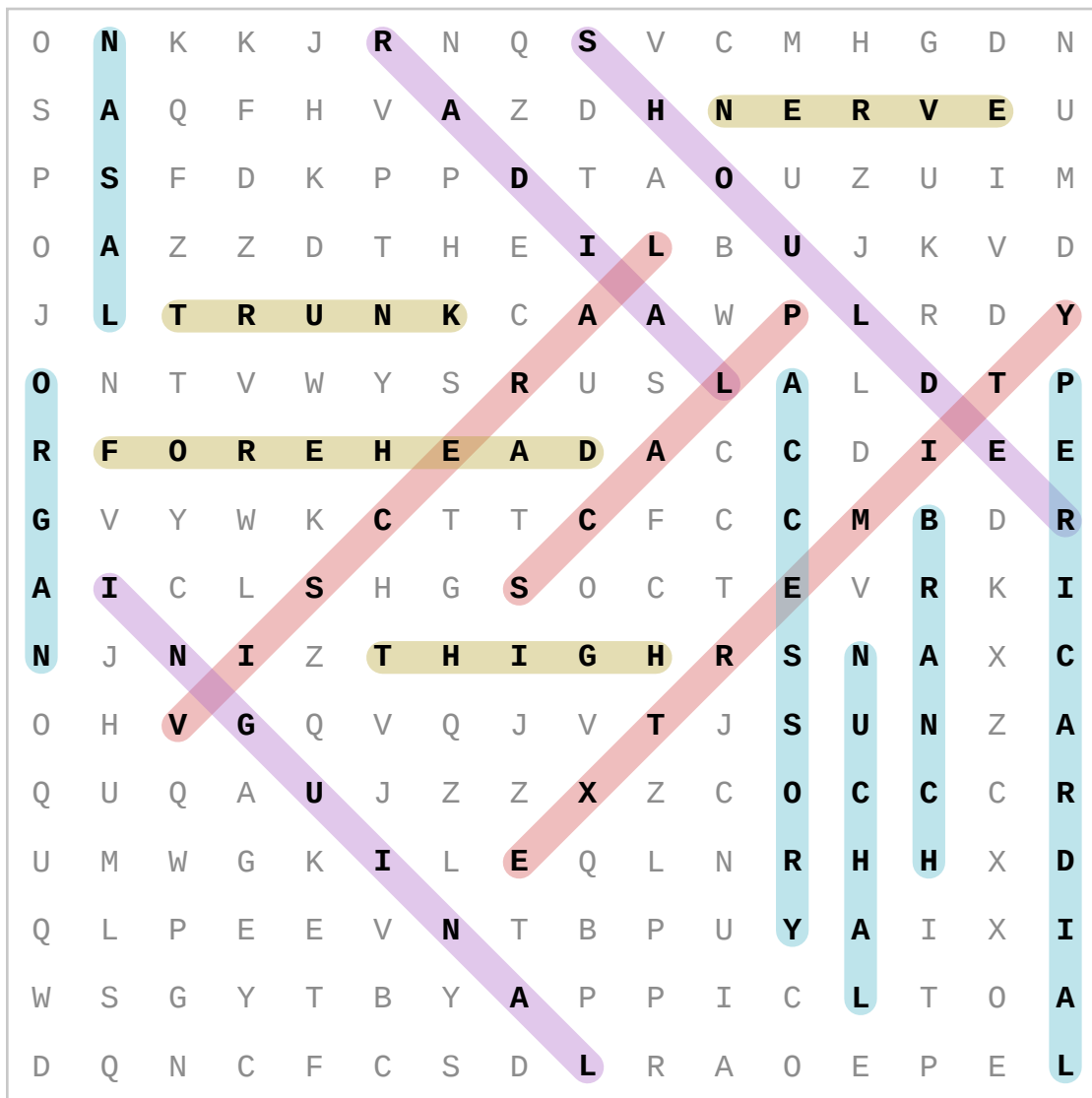

ACCESSORY
EXTREMITY
INGUINAL
NERVE
ORGAN
RADIAL
SHOULDER
TRUNK

BRANCH
FOREHEAD
NASAL
NUCHAL
PERICARDIAL
SCALP
THIGH
VISCERAL