Skeletal System Word Search

Puzzle 1

BONE
BONESTRUCTURE
DIAPHYSIS
FIBULA
ILIUM
LEG
OSSIFICATION
SHOULDER

BONELOSS
CORONOID
EPIPHYSIS
HUMERUS
JOINT
NECK
PALATE
XIPHOID

Skeletal System Word Search

Puzzle-Solution 1



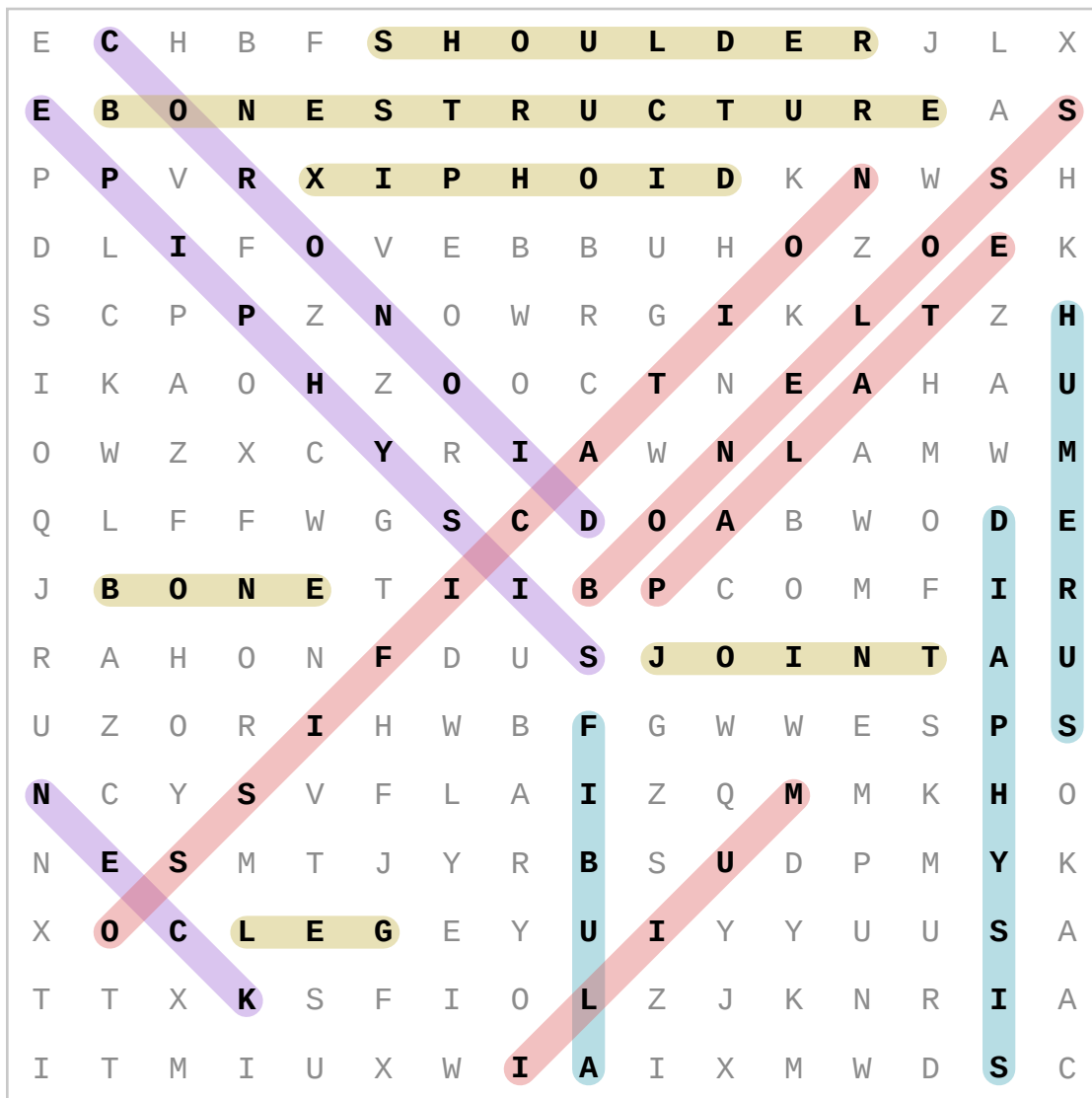

BONE
BONESTRUCTURE
DIAPHRYSIS
FIBULA
ILIUM
LEG
OSSIFICATION
SHOULDER

BONELOSS
CORONOID
EPIPHYSIS
HUMERUS
JOINT
NECK
PALATE
XIPHOID