Skeletal System Word Search

Puzzle 17

ACROMION
ARTICULAR
CANALICULUS
FRACTURE
LIMB
PALATE
STRUCTURE
ULNA

APPENDICULAR
BONEMARROW
CORTEX
IMMOBILITY
METATARSAL
SPONGYBONE
SYNOVIUM
VERTEBRAL

Skeletal System Word Search

Puzzle-Solution 17



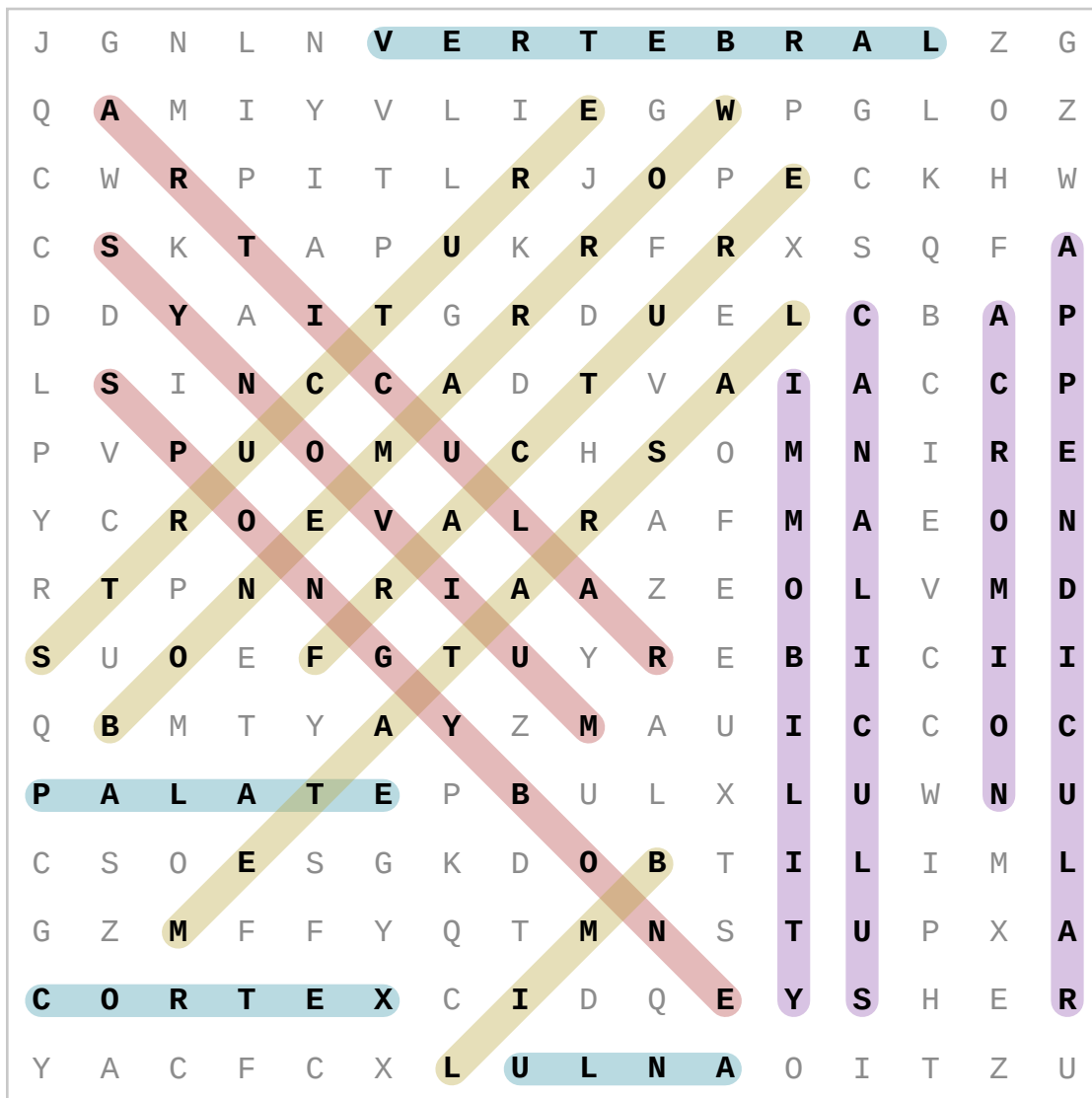

ACROMION
ARTICULAR
CANALICULUS
FRACTURE
LIMB
PALATE
STRUCTURE
ULNA

APPENDICULAR
BONEMARROW
CORTEX
IMMOBILITY
METATARSAL
SPONGYBONE
SYNOVIUM
VERTEBRAL