Skeletal System Word Search

Puzzle 23

ANKLE
CERVICAL
HINGE
LAMELLA
OSTEOCLAST
PERIOSTEUM
SESAMOID
STRUCTURE

CALCIFICATION
COMPACTBONE
LACUNA
MEDULLARY
PELVIC
SACRUM
SPINALCOLUMN
SUTURE

Skeletal System Word Search

Puzzle-Solution 23



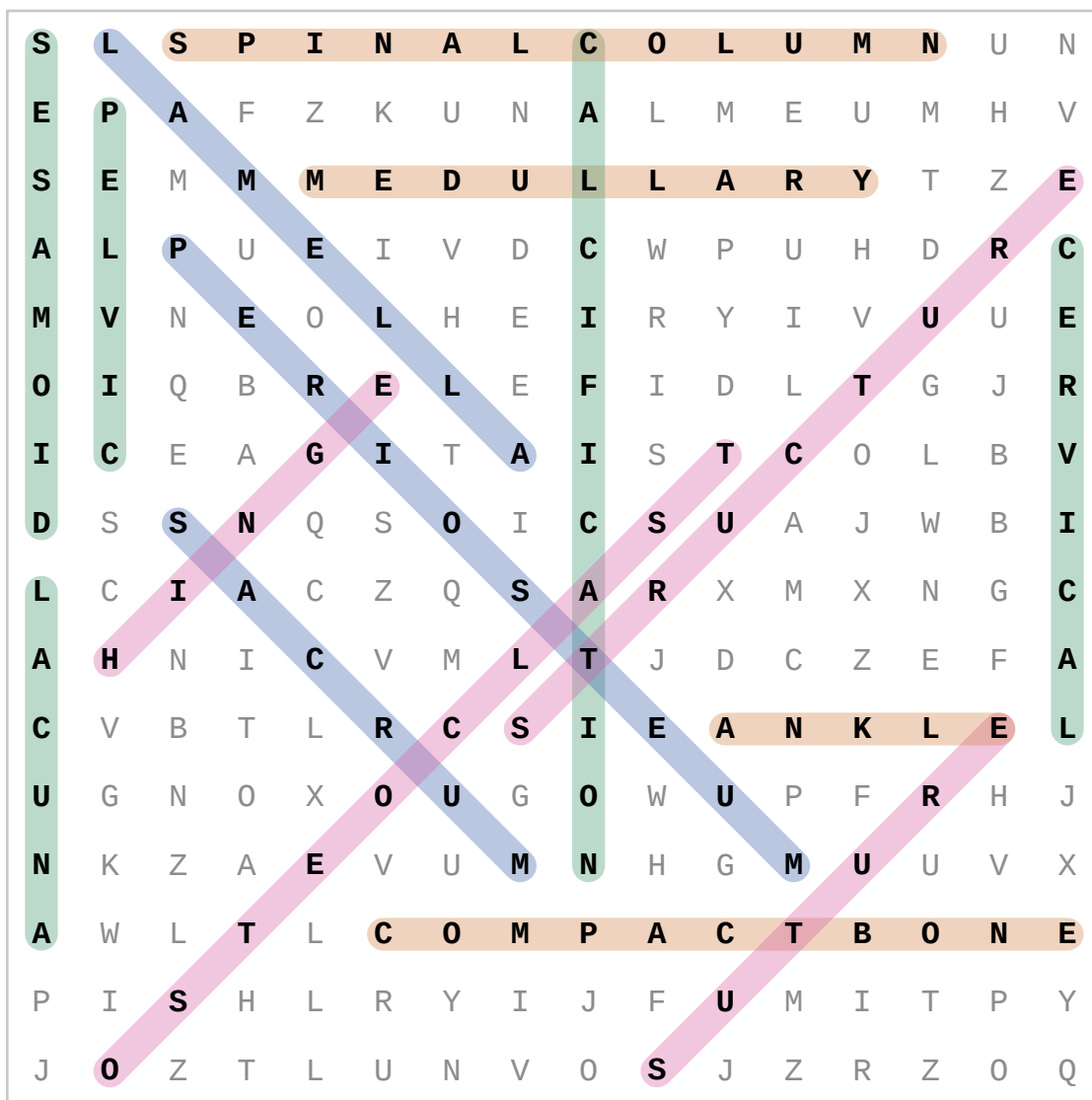

ANKLE
CERVICAL
HINGE
LAMELLA
OSTEOCLAST
PERIOSTEUM
SESAMOID
STRUCTURE

CALCIFICATION
COMPACTBONE
LACUNA
MEDULLARY
PELVIC
SACRUM
SPINALCOLUMN
SUTURE