Skeletal System Word Search

Puzzle 29

ABDUCTION
AXIS
CANALICULUS
CORTICAL
HYALINE
MEDULLARY
OSSIFICATION
SESAMOID

ALVEOLAR
BONECELL
COMPACTBONE
FLATBONE
LUMBAR
METATARSAL
OSTEOCYTE
SYNOVIUM

Skeletal System Word Search

Puzzle-Solution 29



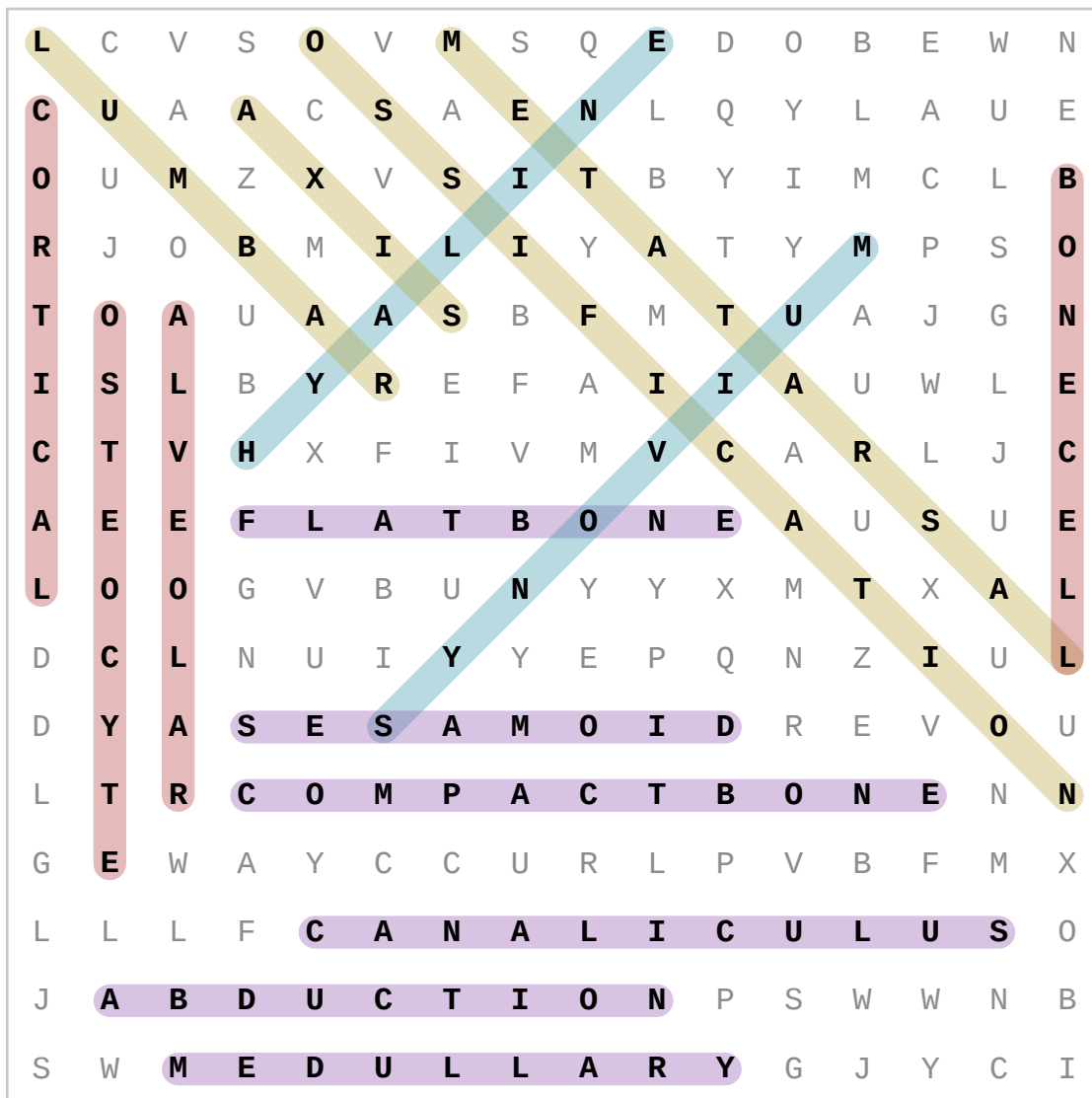

ABDUCTION
AXIS
CANALICULUS
CORTICAL
HYALINE
MEDULLARY
OSSIFICATION
SESAMOID

ALVEOLAR
BONECELL
COMPACTBONE
FLATBONE
LUMBAR
METATARSAL
OSTEOCYTE
SYNOVIUM