

Skeletal System Word Search

Puzzle 37

ANKLE
BONE
BONEMARROW
CANALICULUS
CURVATURE
HYOID
MANUBRIUM
SYNCHONDROSIS

APPENDICULAR
BONELOSS
CALCIFICATION
CARPAL
FLATBONE
LAMELLA
MEDULLARY
TARSUS

Skeletal System Word Search

Puzzle-Solution 37



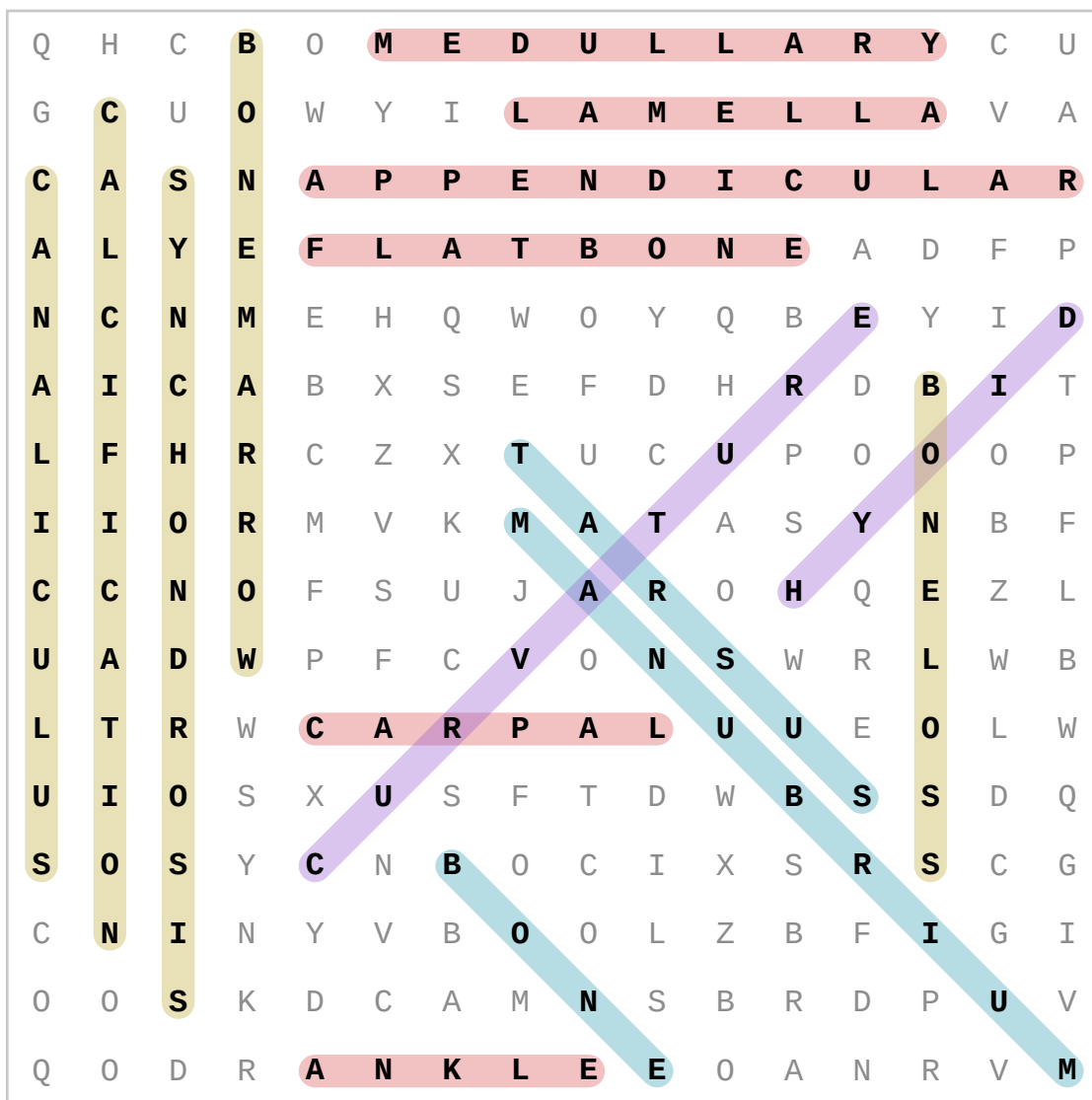

ANKLE
BONE
BONEMARROW
CANALICULUS
CURVATURE
HYOID
MANUBRIUM
SYNCHONDROSIS

APPENDICULAR
BONELOSS
CALCIFICATION
CARPAL
FLATBONE
LAMELLA
MEDULLARY
TARSUS