Skeletal System Word Search

Puzzle 38

ABDUCTION
CARPUS
EPIPHYSEAL
LIGAMENT
OSTEOBLAST
STABILITY
TARSUS
ULNA

ACETABULUM
COMPACTBONE
LACUNA
MARROW
SPHENOID
STRUCTURE
TEMPORAL
ZYGOMATIC

Skeletal System Word Search

Puzzle-Solution 38



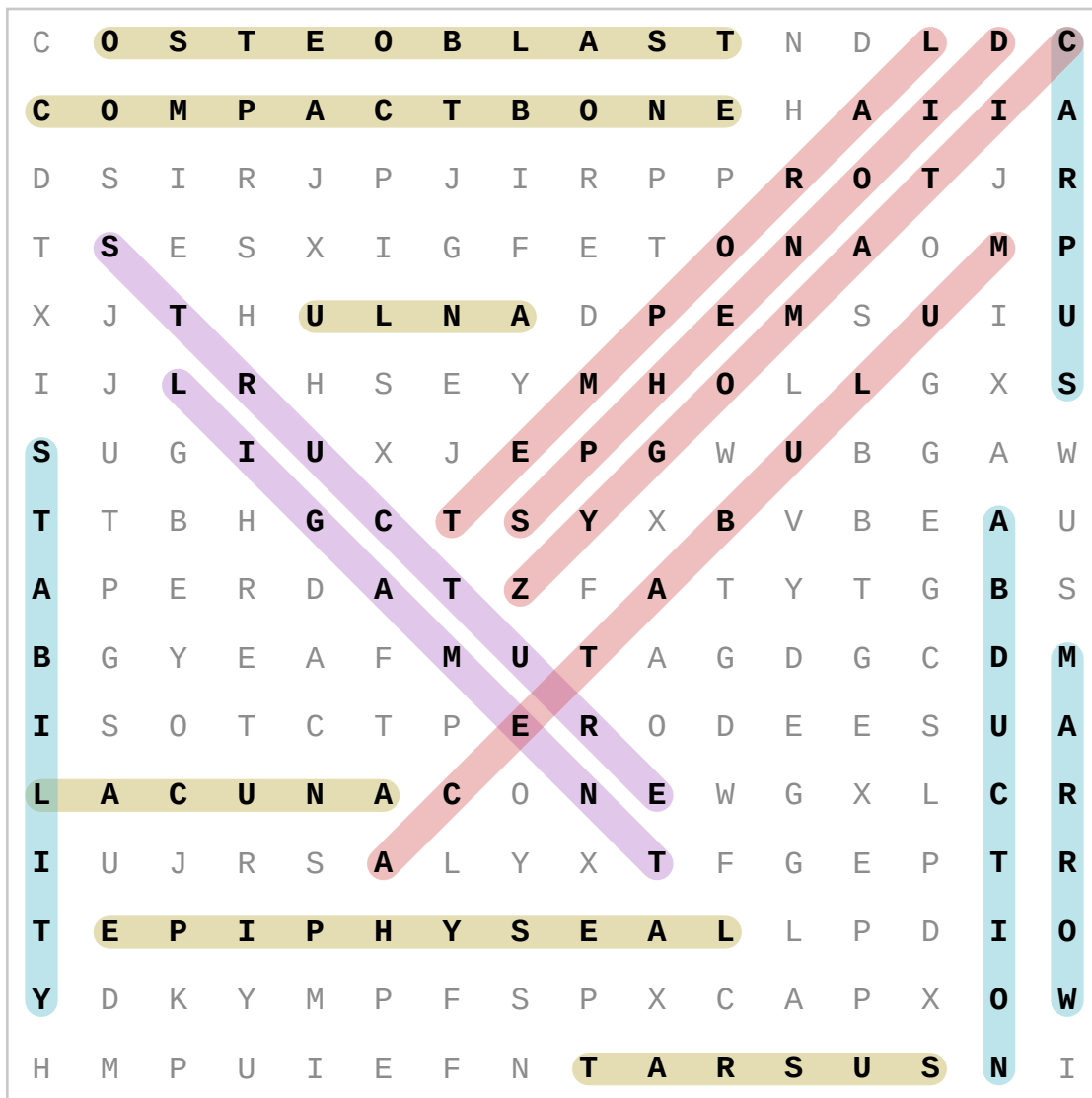

ABDUCTION
CARPUS
EPIPHYSEAL
LIGAMENT
OSTEOBLAST
STABILITY
TARSUS
ULNA

ACETABULUM
COMPACTBONE
LACUNA
MARROW
SPHENOID
STRUCTURE
TEMPORAL
ZYGOMATIC