Skeletal System Word Search

Puzzle 63

ACROMION
BONE
CALCIFIED
CONDYLE
DIAPHYSIS
METATARSAL
SHOULDER
STERNUM

AXIAL
CALCANEUS
CANAL
CORTICAL
FOREARM
OSTEOCLAST
SPINALCOLUMN
TARSAL

Skeletal System Word Search

Puzzle-Solution 63



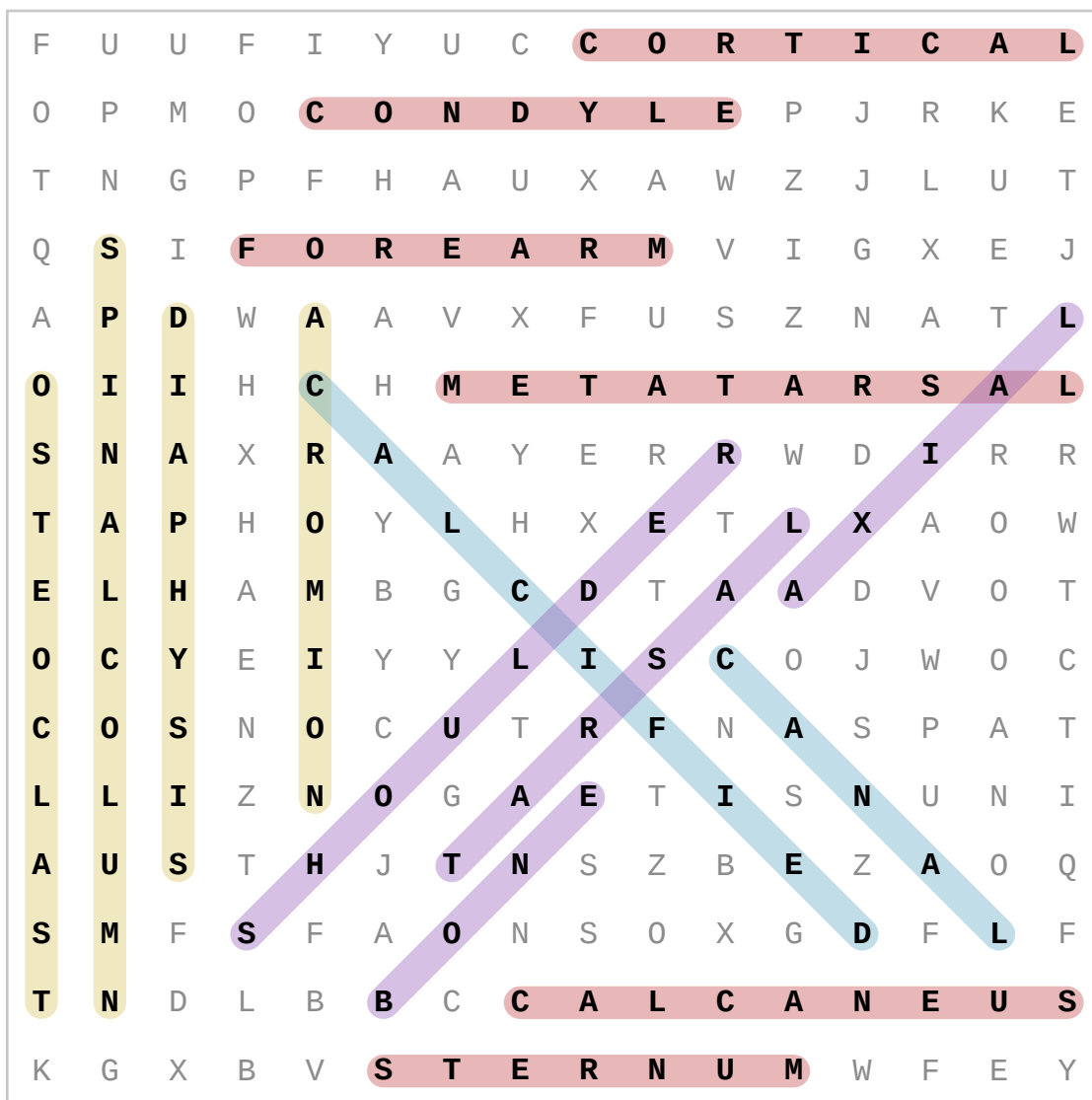

ACROMION
BONE
CALCIFIED
CONDYLE
DIAPHYSIS
METATARSAL
SHOULDER
STERNUM

AXIAL
CALCANES
CANAL
CORTICAL
FOREARM
OSTEOCLAST
SPINALCOLUMN
TARSAL