Skeletal System Word Search

Puzzle 68

AXIAL
BONEVOLUME
EPIPHYSIS
HEEL
METACARPAL
PHALANX
SPINE
TRABECULAR

BODY
COMPACTBONE
HAND
LUMBAR
OSTEOCYTE
SPINALCOLUMN
SYNOVIUM
WRIST

Skeletal System Word Search

Puzzle-Solution 68



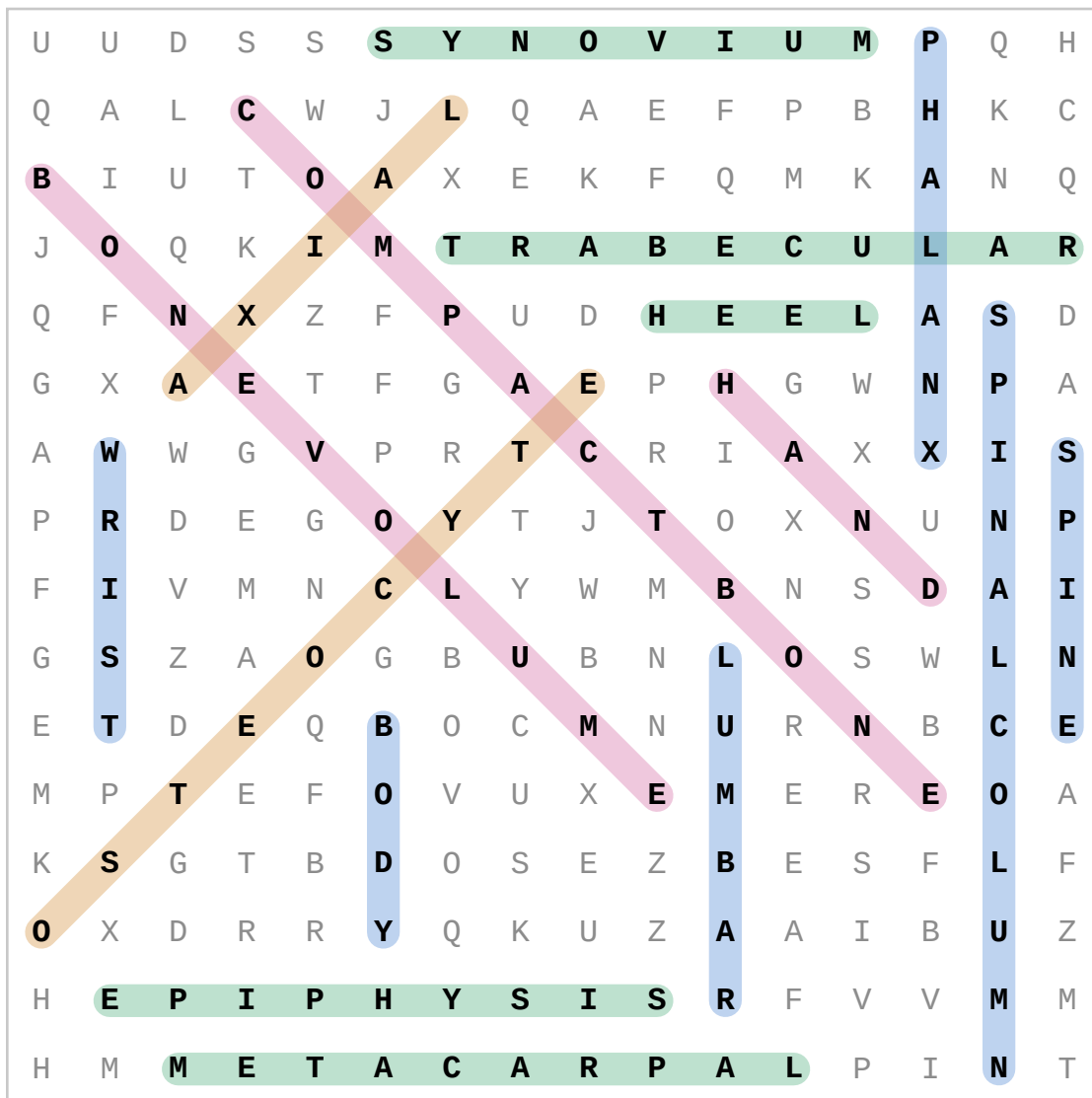

AXIAL
BONEVOLUME
EPIPHYSIS
HEEL
METACARPAL
PHALANX
SPINE
TRABECULAR

BODY
COMPACTBONE
HAND
LUMBAR
OSTEOCYTE
SPINALCOLUMN
SYNOVIUM
WRIST