Skeletal System Word Search

Puzzle 70

BONE
CALCANEUS
COMPACTBONE
HAVERSIAN
METACARPAL
STERNUM
TIBIA
WRIST

BONEVOLUME
CERVICAL
CRANIUM
HYALINE
NECK
STRUCTURE
VERTEBRAL
XIPHOID

Skeletal System Word Search

Puzzle-Solution 70



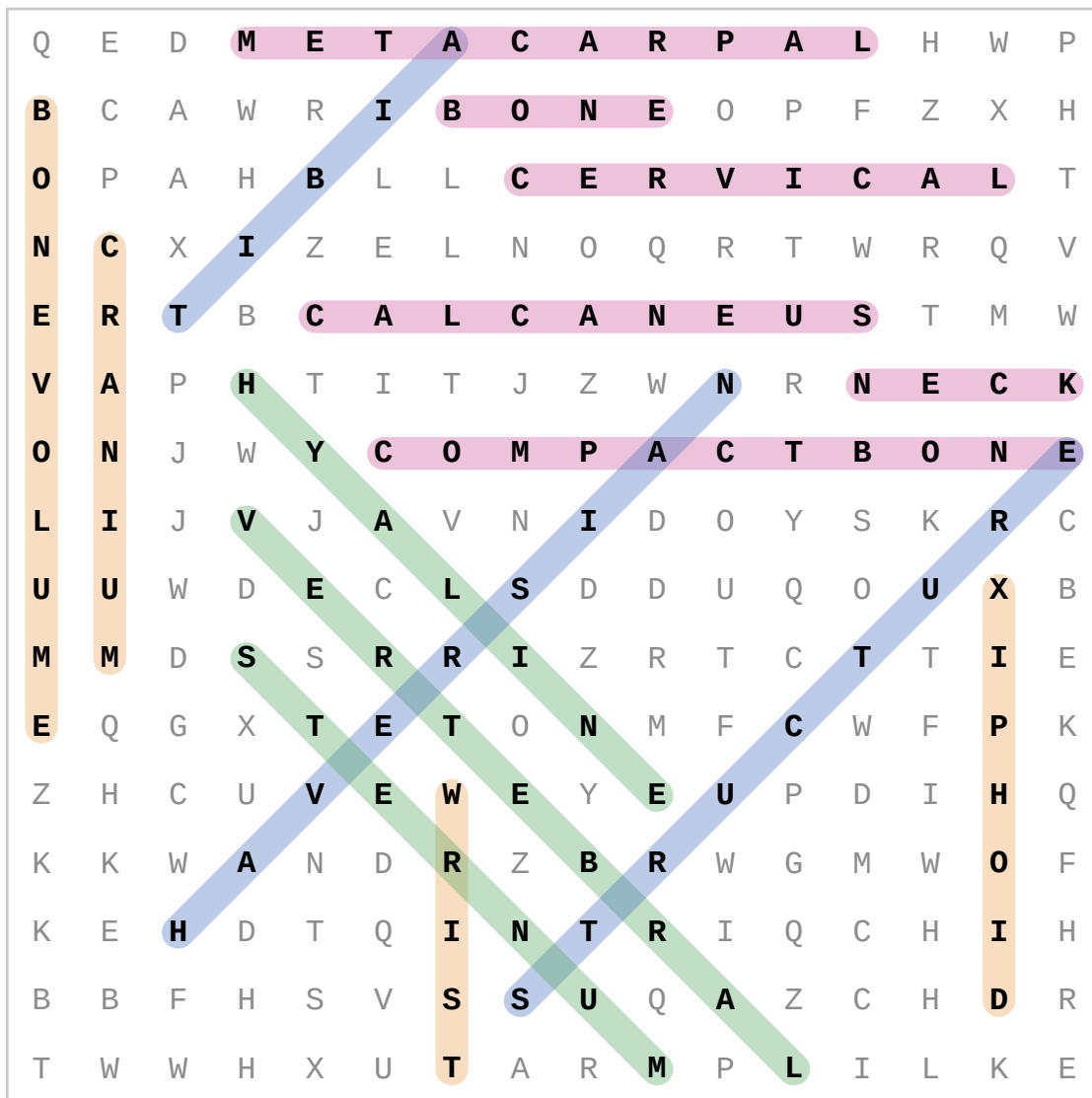

BONE
CALCANEUS
COMPACTBONE
HAVERSIAN
METACARPAL
STERNUM
TIBIA
WRIST

BONEVOLUME
CERVICAL
CRANIUM
HYALINE
NECK
STRUCTURE
VERTEBRAL
XIPHOID