Skeletal System Word Search

Puzzle 71

ARTICULAR
CORTICAL
HAMATE
JOINT
LUMBAR
PELVIC
RIB
SPONGYBONE

CALCIFIED
CURVATURE
HAND
LIMB
MANDIBLE
PIVOT
SHOULDER
VERTEBRAL

Skeletal System Word Search

Puzzle-Solution 71



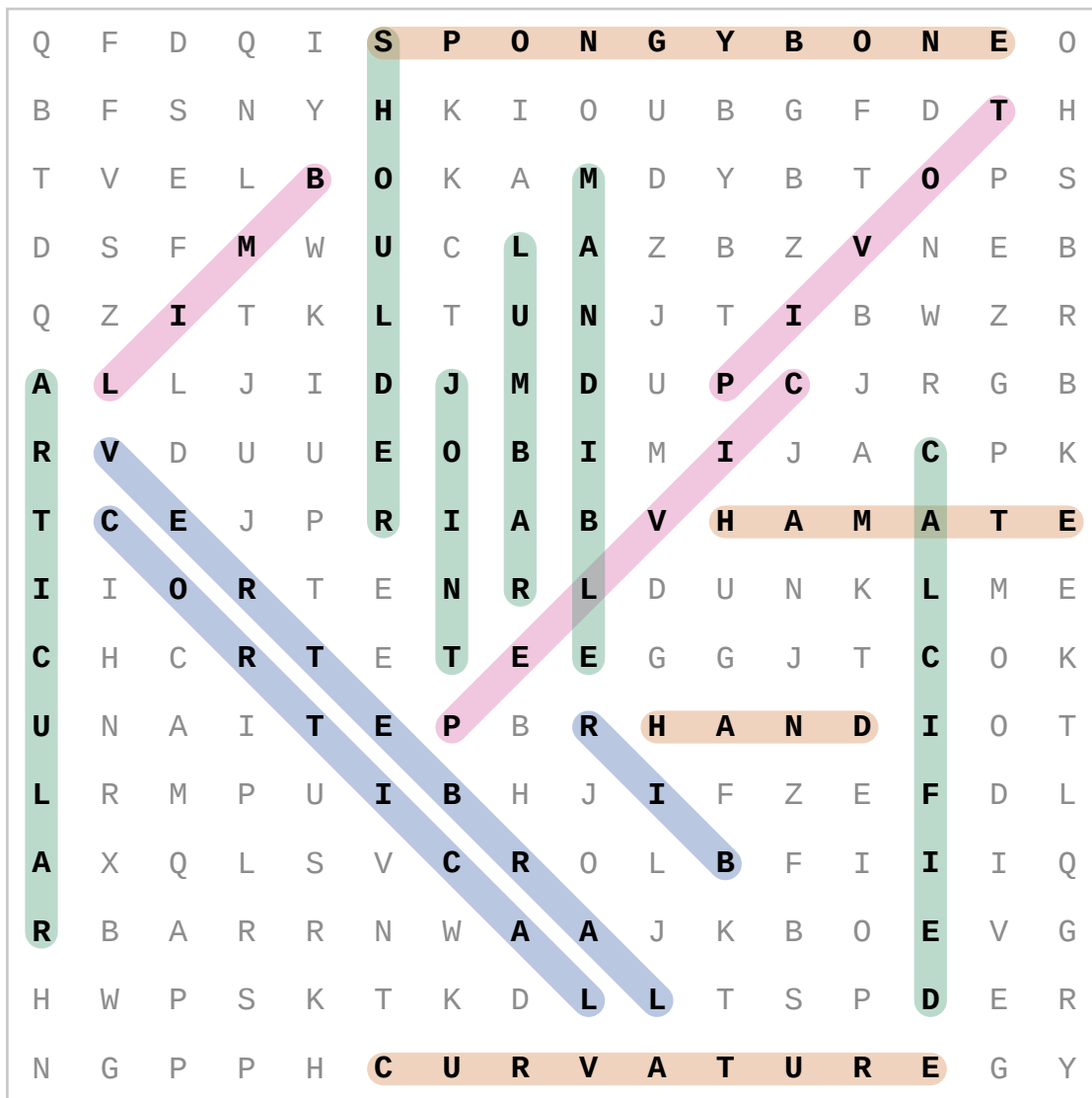

ARTICULAR
CORTICAL
HAMATE
JOINT
LUMBAR
PELVIC
RIB
SPONGYBONE

CALCIFIED
CURVATURE
HAND
LIMB
MANDIBLE
PIVOT
SHOULDER
VERTEBRAL