Skeletal System Word Search

Puzzle 83

ALVEOLAR
CORTEX
CRANIUM
HUMERUS
MANDIBLE
OSTEON
STERNUM
TIBIA

BONEVOLUME
CORTICAL
CURVATURE
ISCHIUM
MOVEMENT
PALATE
TENDON
VERTEBRA

Skeletal System Word Search

Puzzle-Solution 83



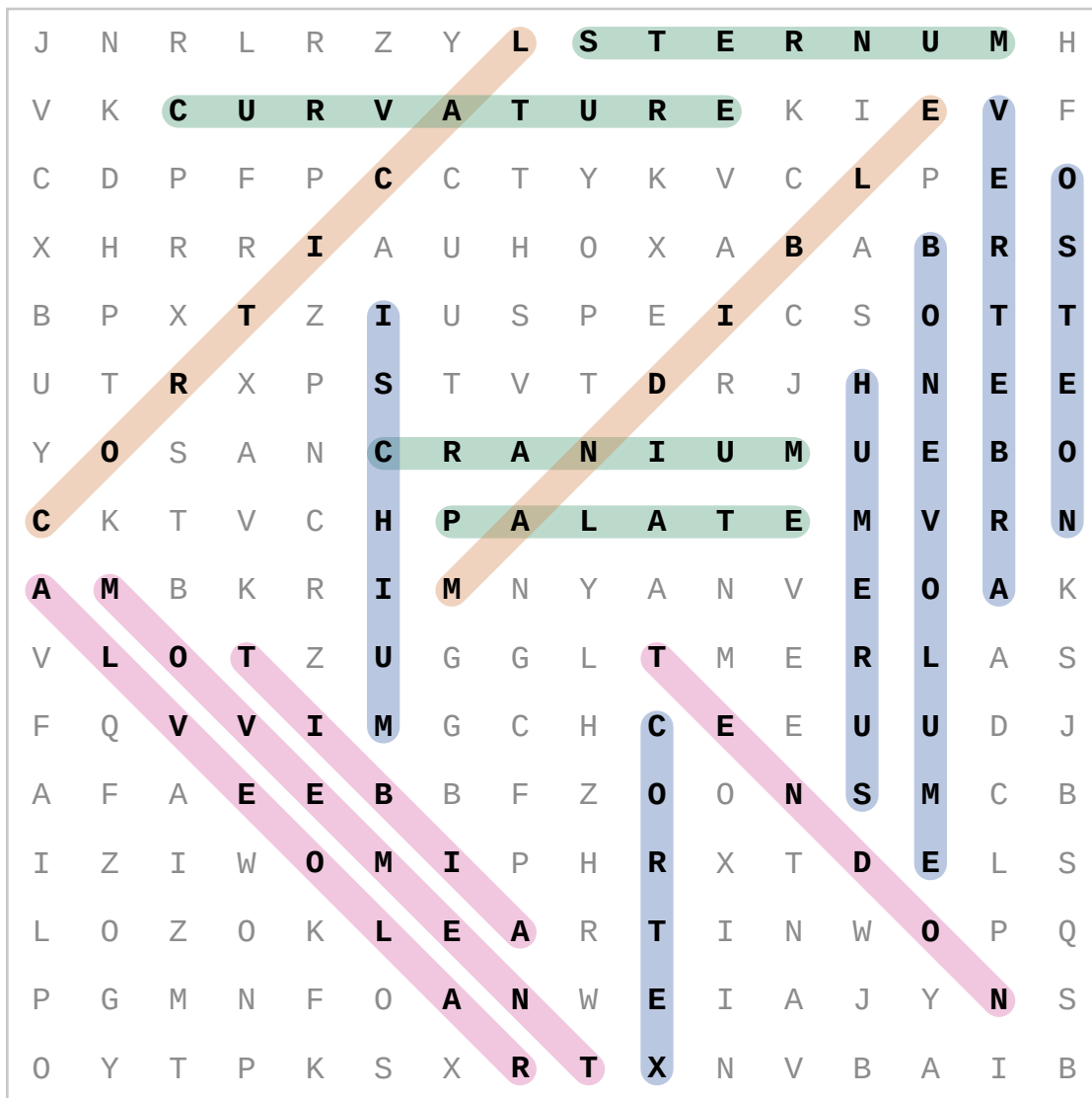

ALVEOLAR
CORTEX
CRANIUM
HUMERUS
MANDIBLE
OSTEON
STERNUM
TIBIA

BONEVOLUME
CORTICAL
CURVATURE
ISCHIUM
MOVEMENT
PALATE
TENDON
VERTEBRA