Skeletal System Word Search

Puzzle 94

ACETABULUM
ARCH
CANAL
HYOID
MEDULLARY
METATARSAL
PIVOT
TIBIA

ALVEOLAR
BONE
ENDOSTEUM
LEG
METACARPAL
PELVIS
SHOULDER
ULNA

Skeletal System Word Search

Puzzle-Solution 94



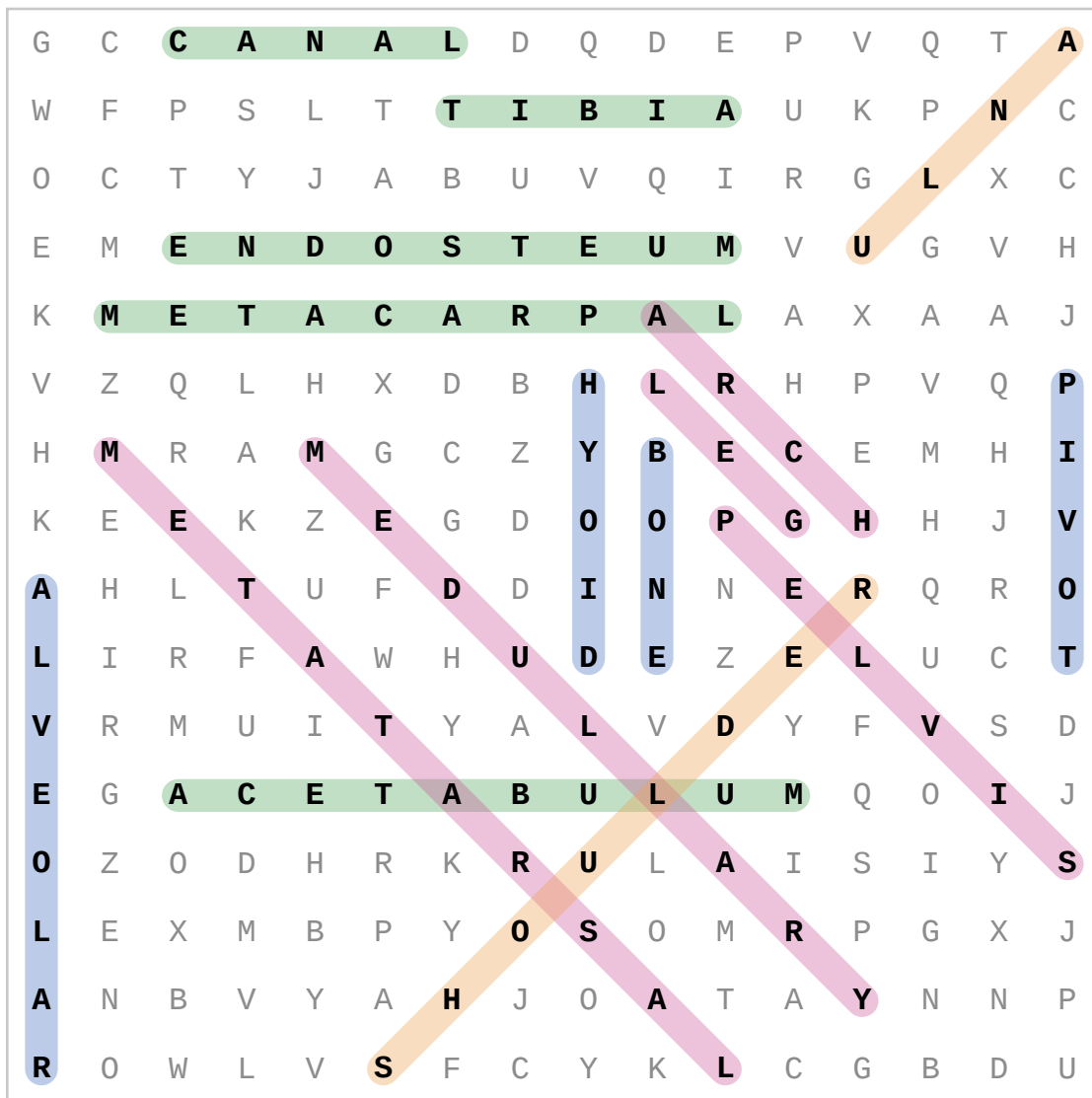

ACETABULUM
ARCH
CANAL
HYOID
MEDULLARY
METATARSAL
PIVOT
TIBIA

ALVEOLAR
BONE
ENDOSTEUM
LEG
METACARPAL
PELVIS
SHOULDER
ULNA